



Anatomie

Membres Supérieurs et Inférieurs

(Ce diaporama n'est qu'un complément du cours !)

Licence STAPS – LBMC01, 2004-2005

Serge Mesure

measure.serge@staps.univ-mrs.fr

Les illustrations proviennent :

- **Des différents sites internet pré cités,**
- **Des livres de :**
 - **NetterL., Interactive atlas of human anatomy, Novartis, 1995, ISBN: 0 914168-21-5**
 - **Brison J. et Castaing J., Les feuillets d'anatomies (3 tomes), ISBN: 2 2240057-X**
 - **Kapandji I., Physiologie articulaire (3 tomes), ISBN : 2 22400009-X**
 - **Les livres de Dufour F., (3 tomes), Calais
Germain B., (2 tomes)...**

L'ÉPAULE

(anatomie)
(arthrologie)
(cinésiologie)



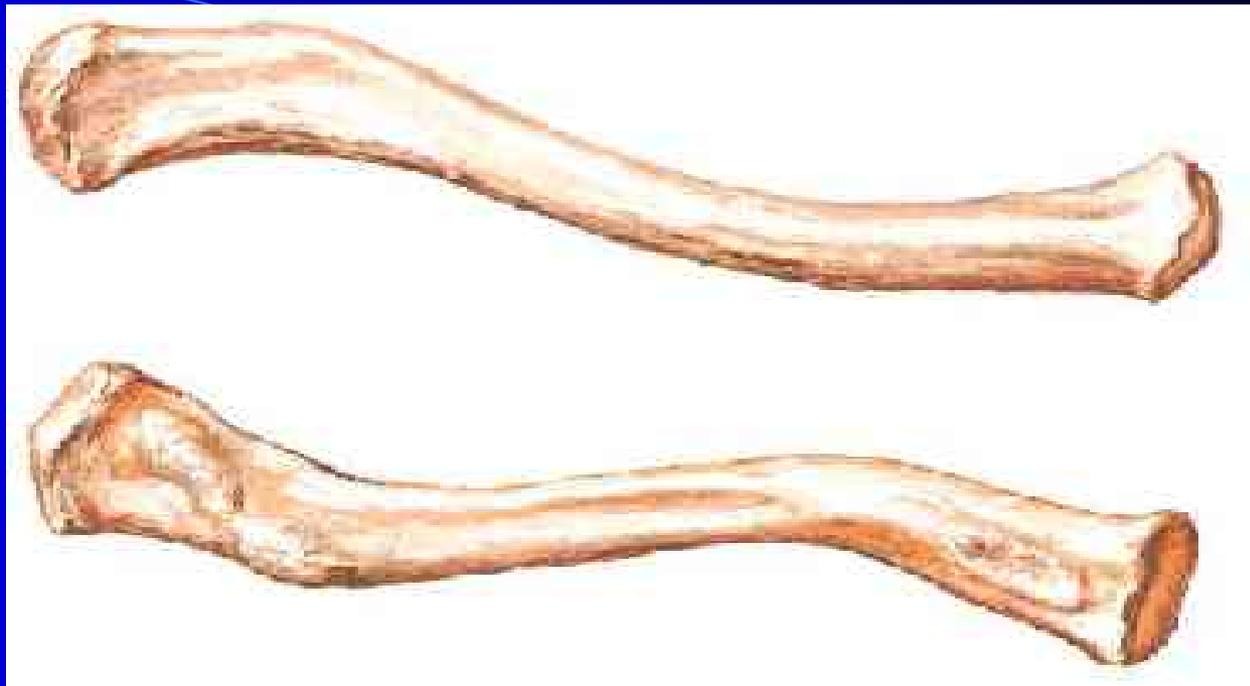

CLAVICULE : Face crâniale
(ou supérieure)



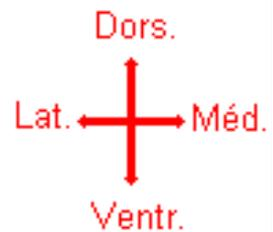

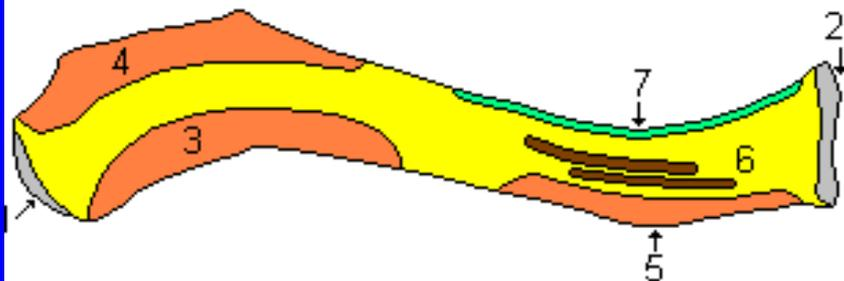

CLAVICULE : Face caudale
(ou inférieure)

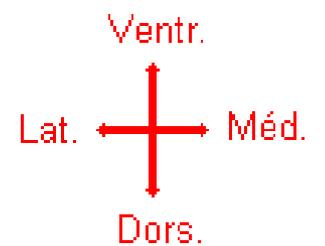

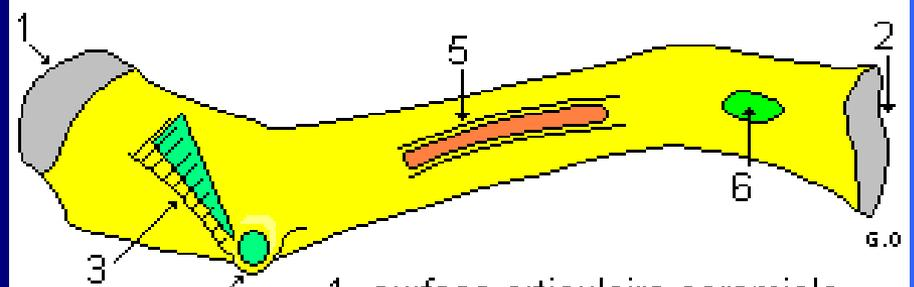

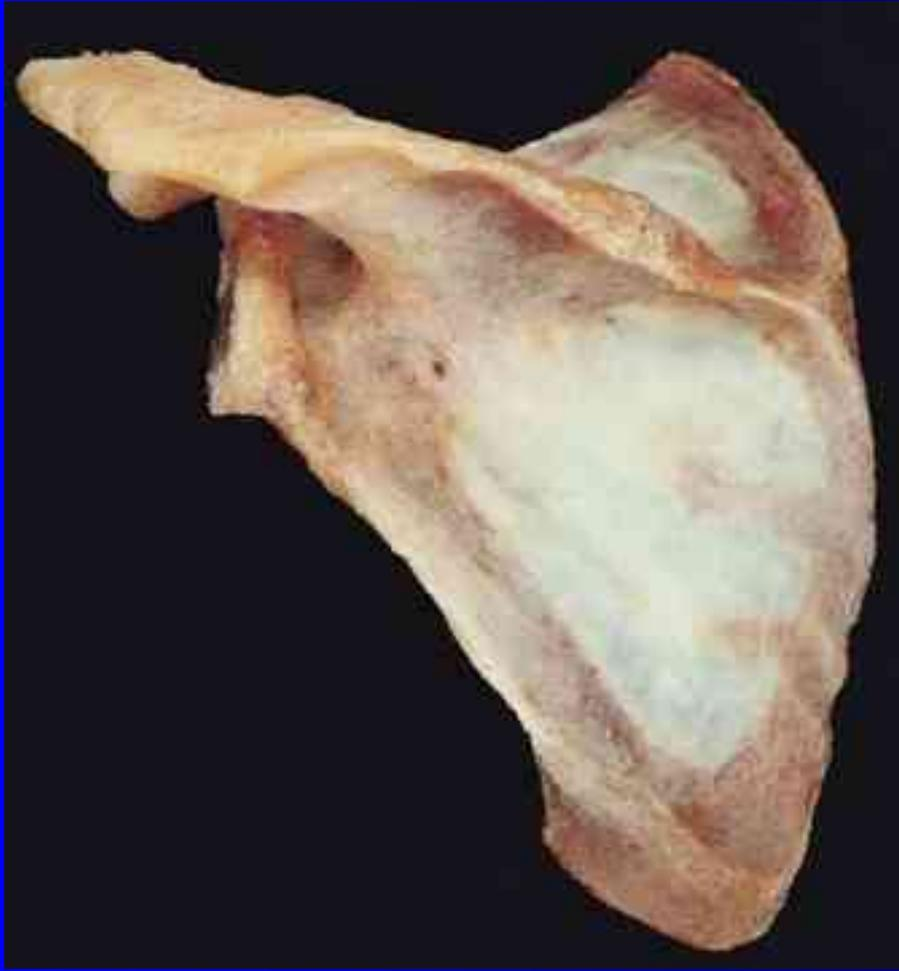

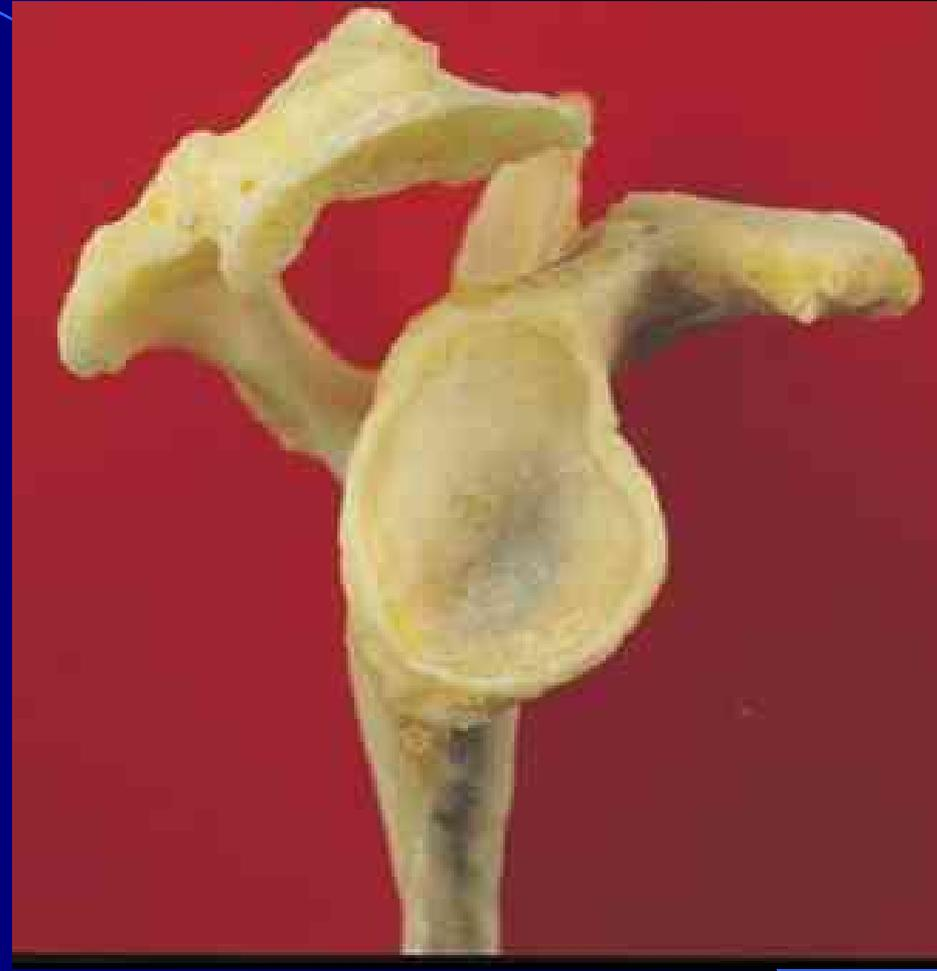

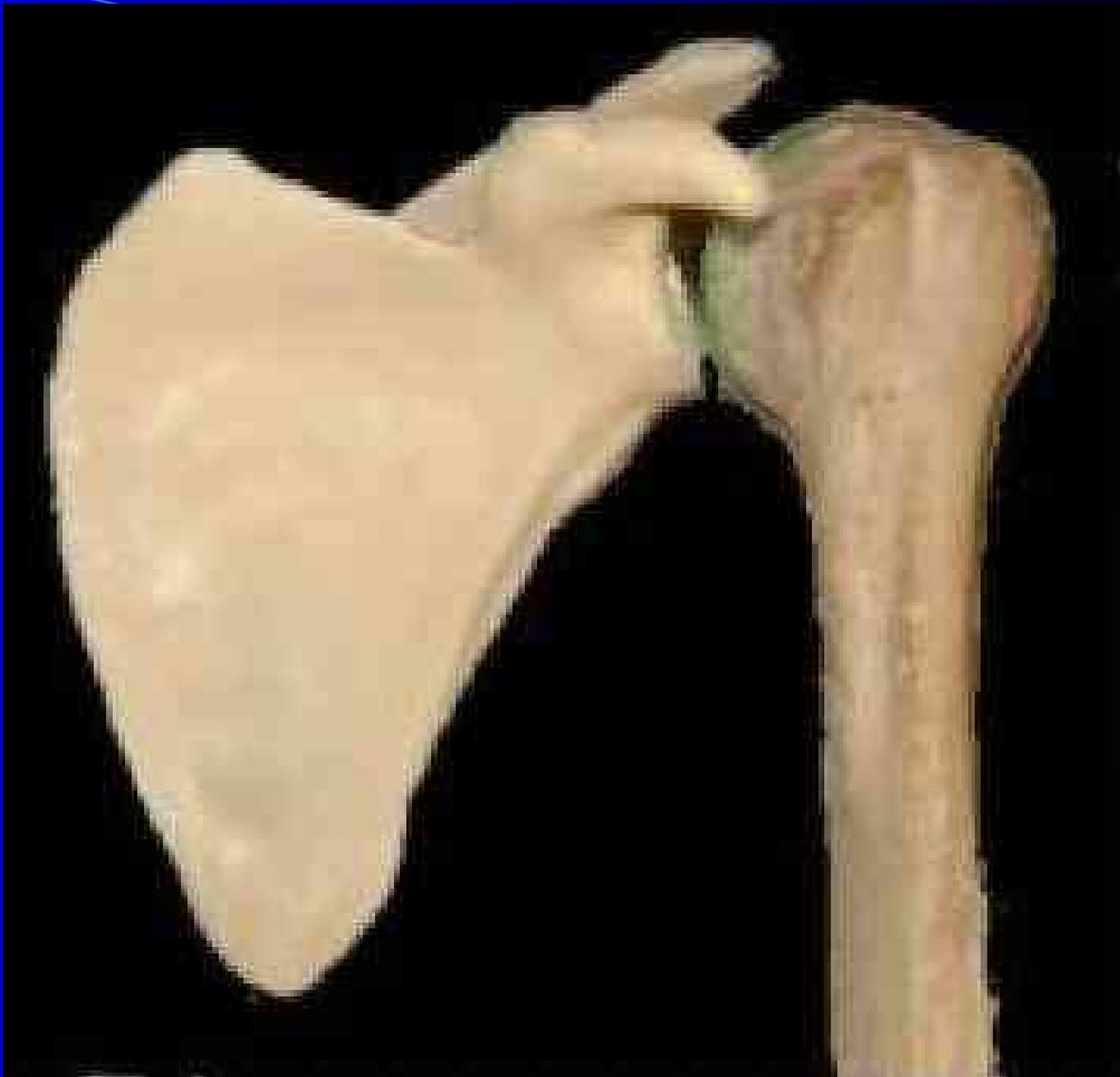

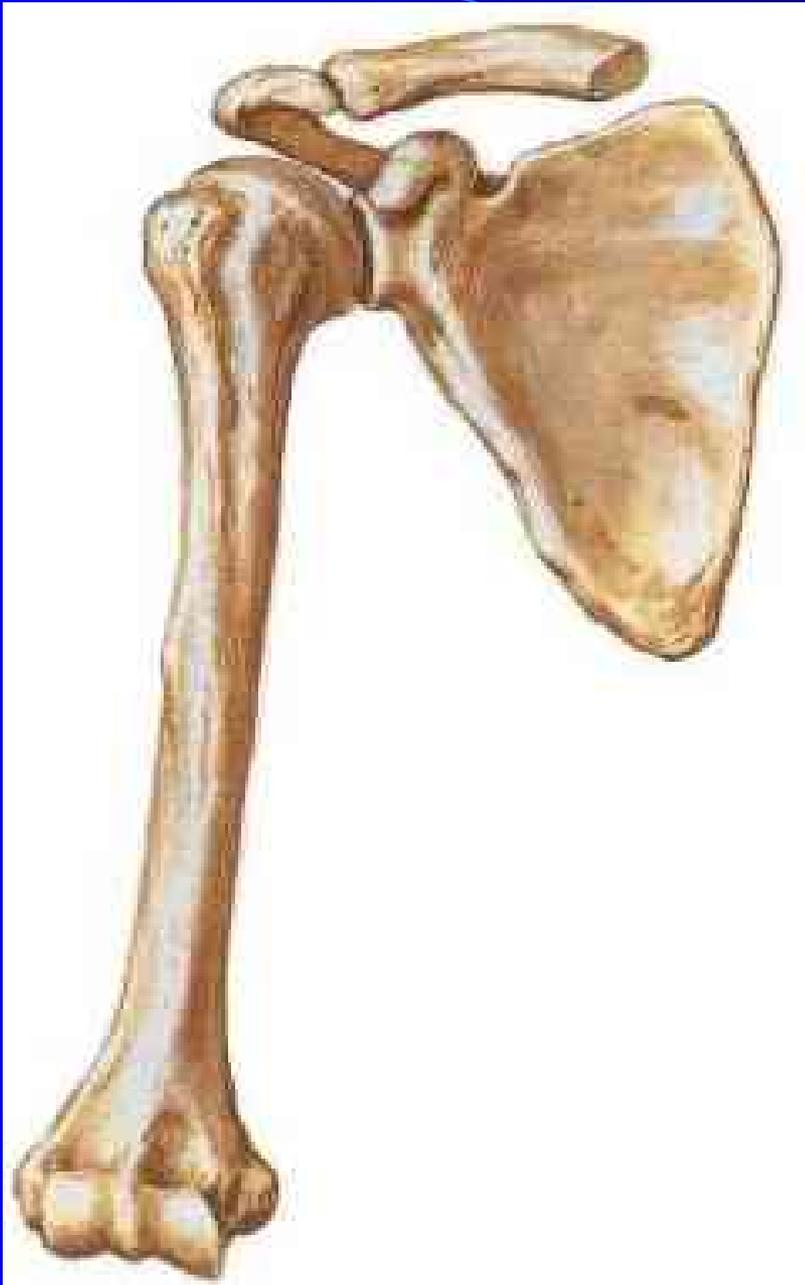

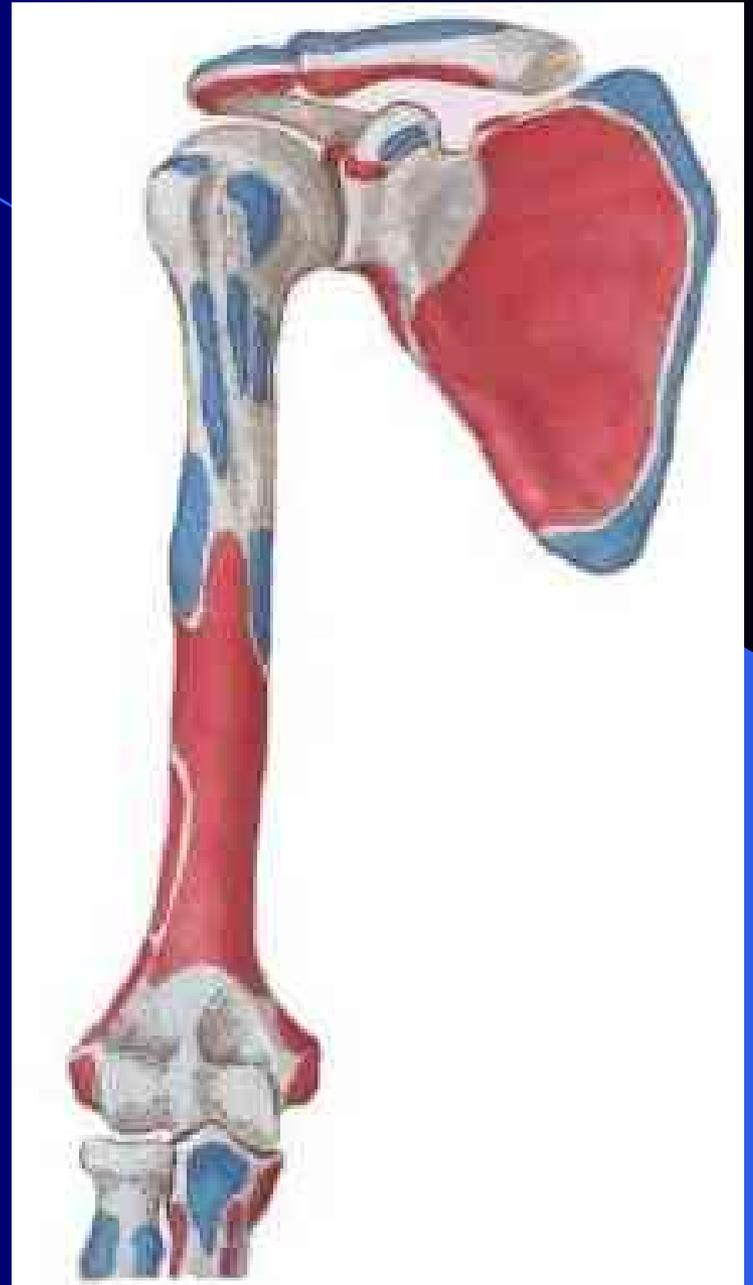

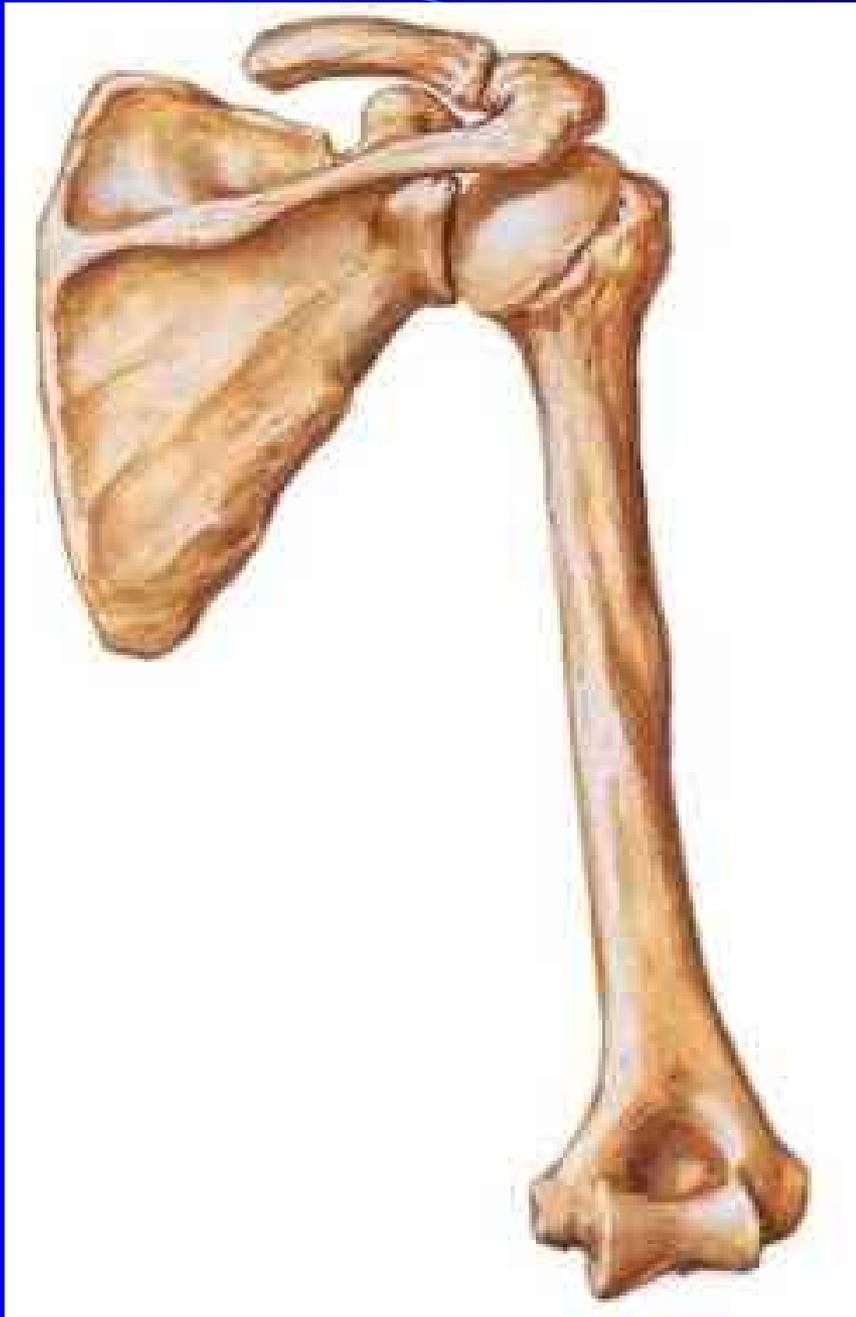

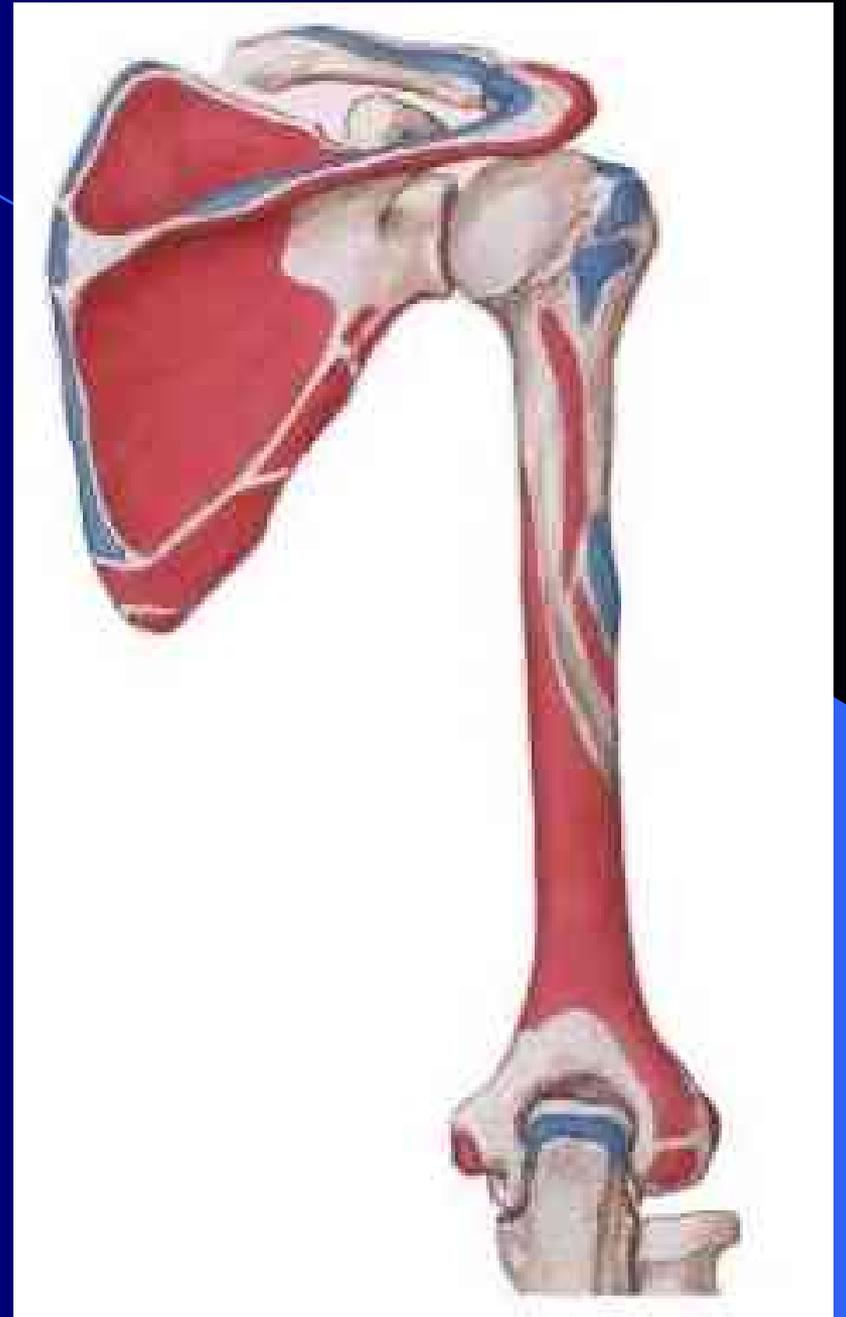

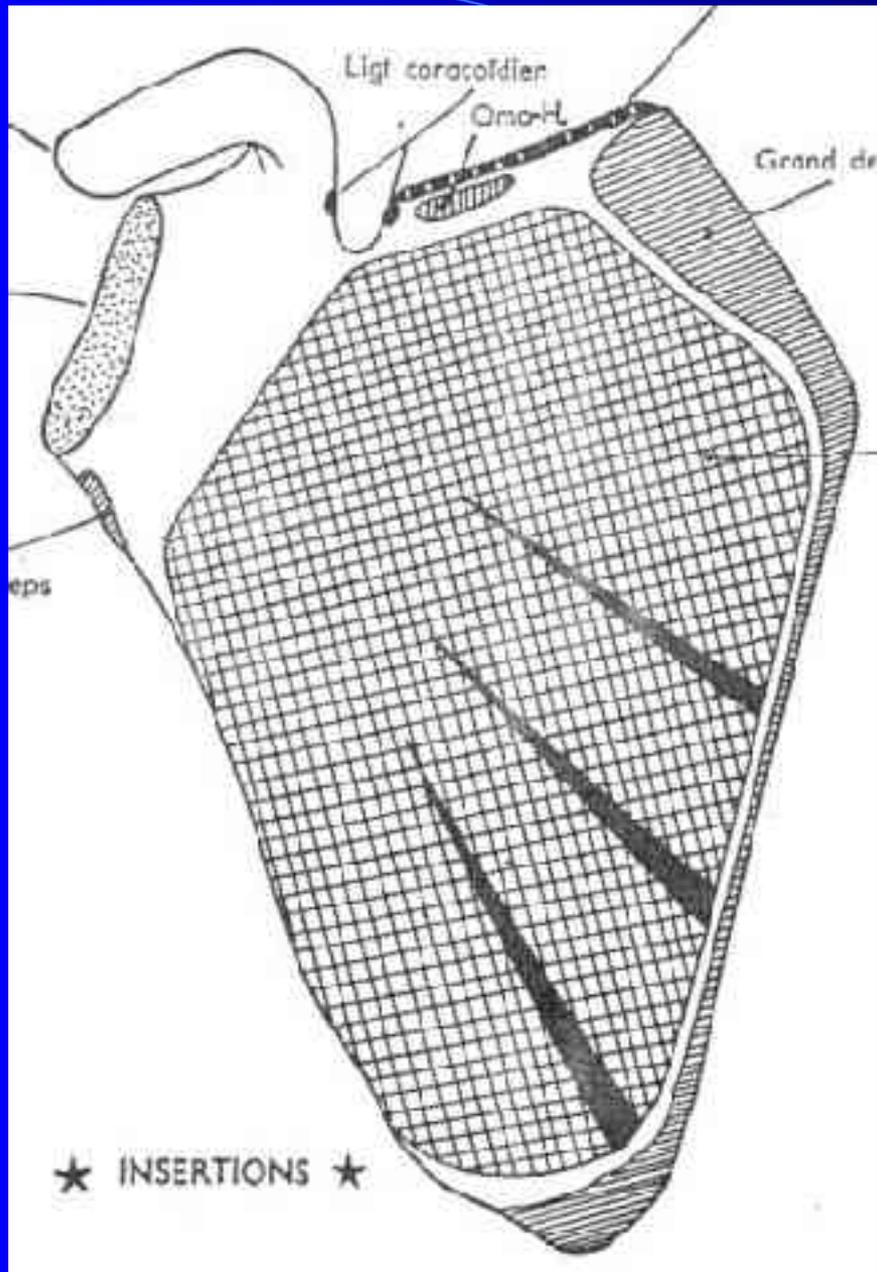

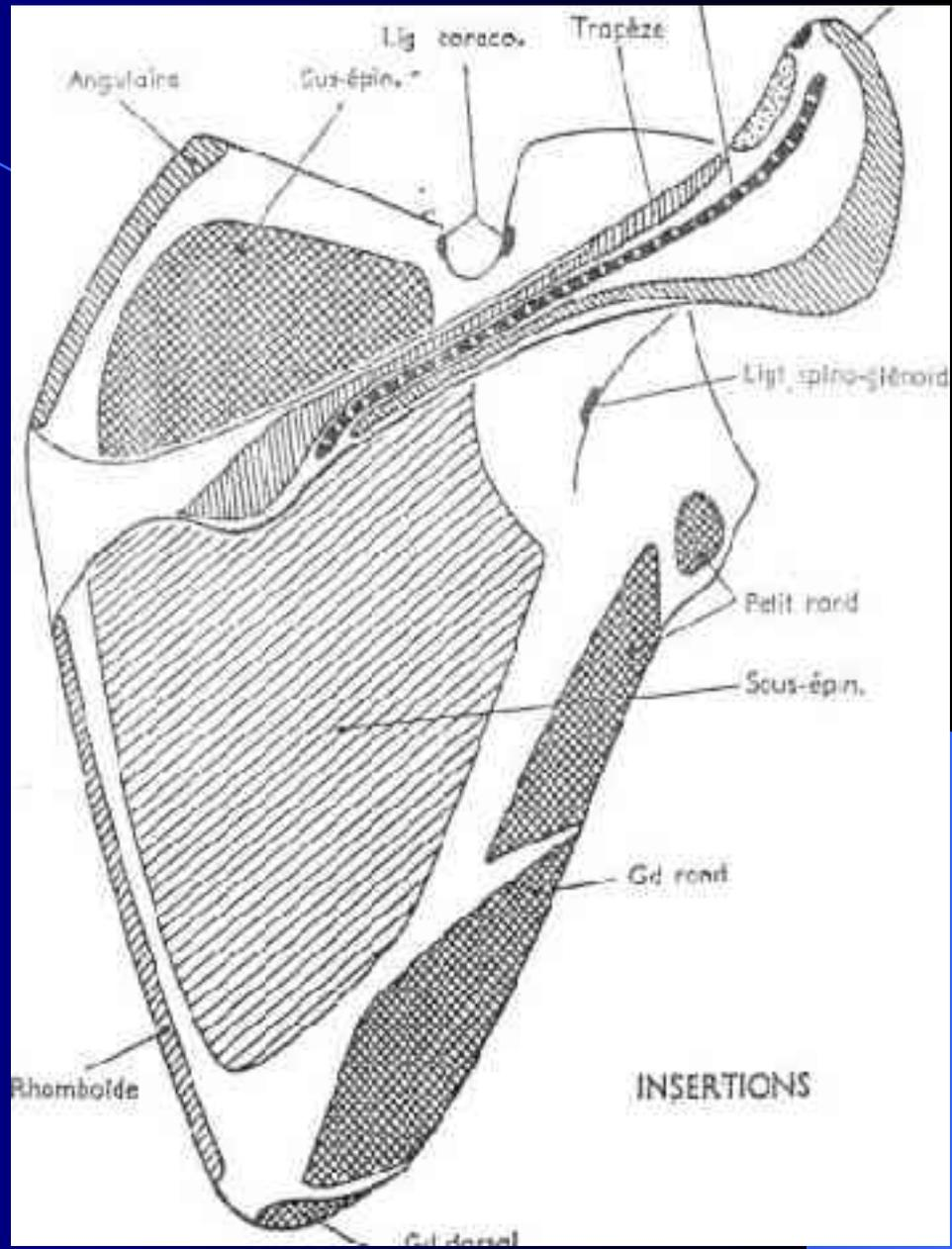

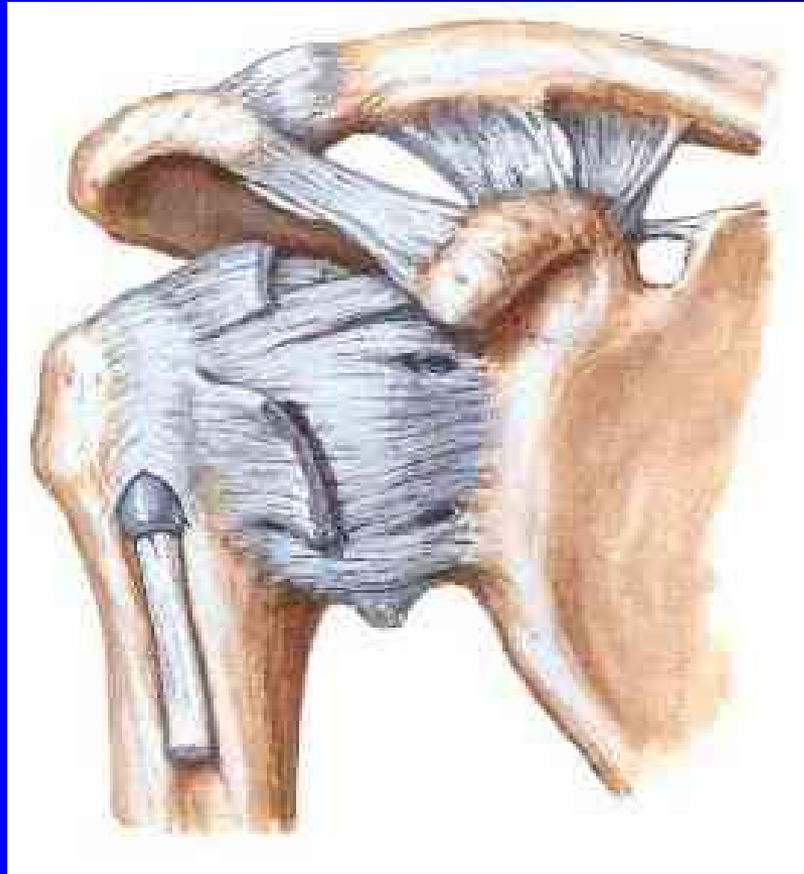

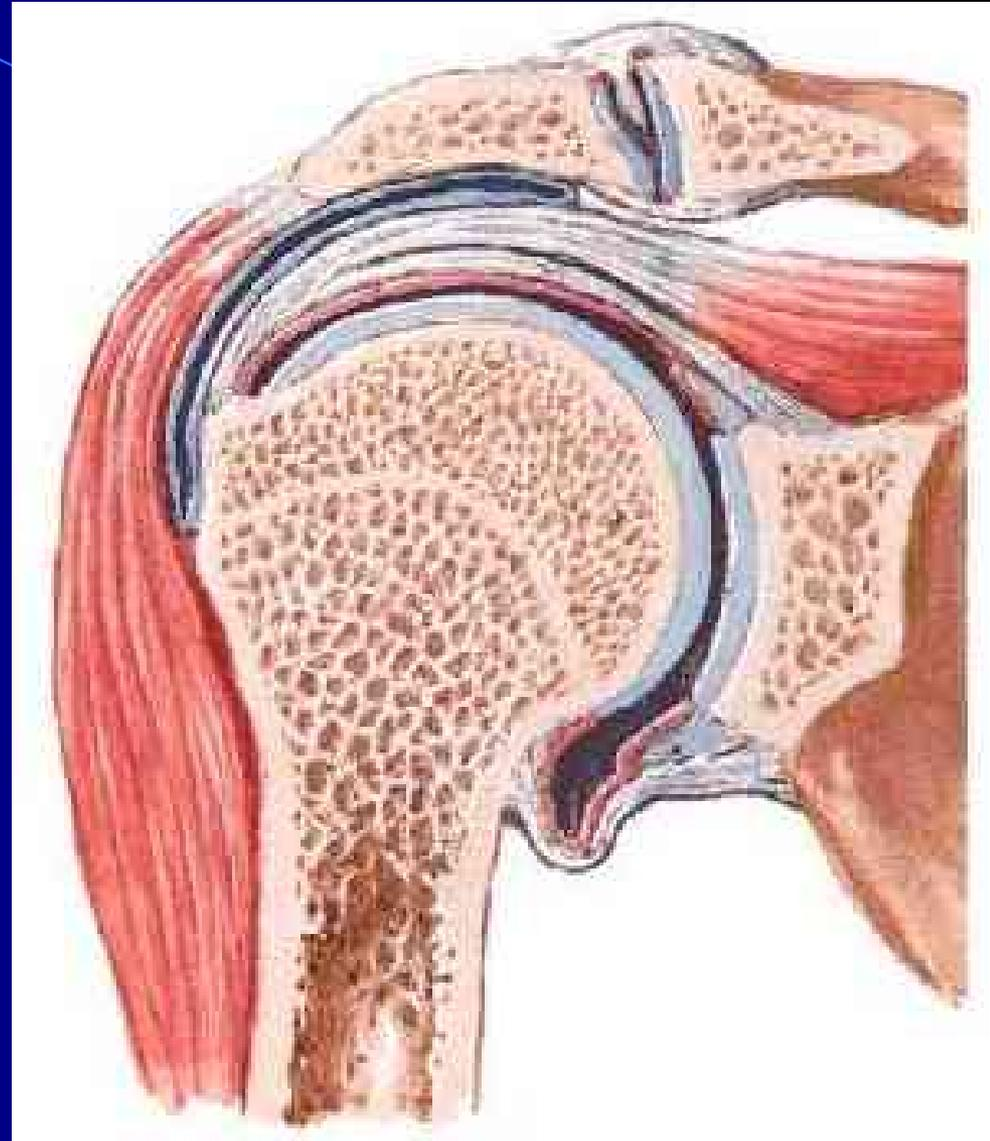

RAPPELS

ANATOMIQUES



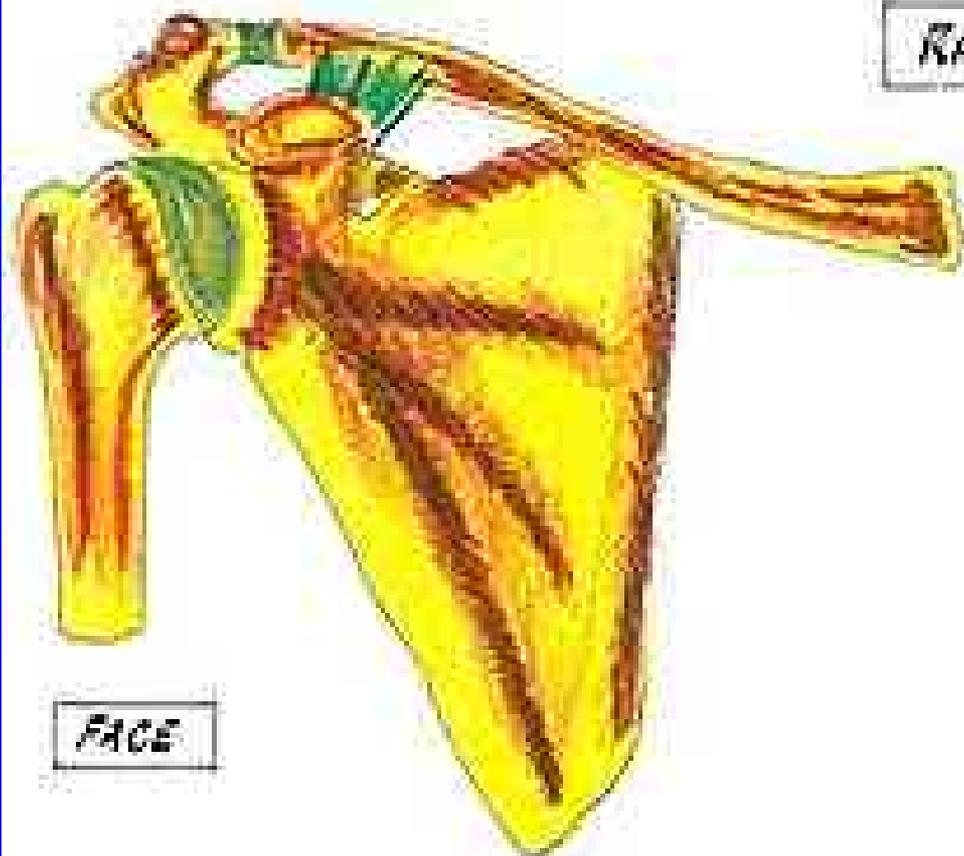

FACE

1 LIGAMENT ACCROMIOCLAVICULAIRE

2 LIGAMENT TRAPEZOÏDE

3 LIGAMENT CONOÏDE

4 LIGAMENT CORACOACROMIAL



PROFIL

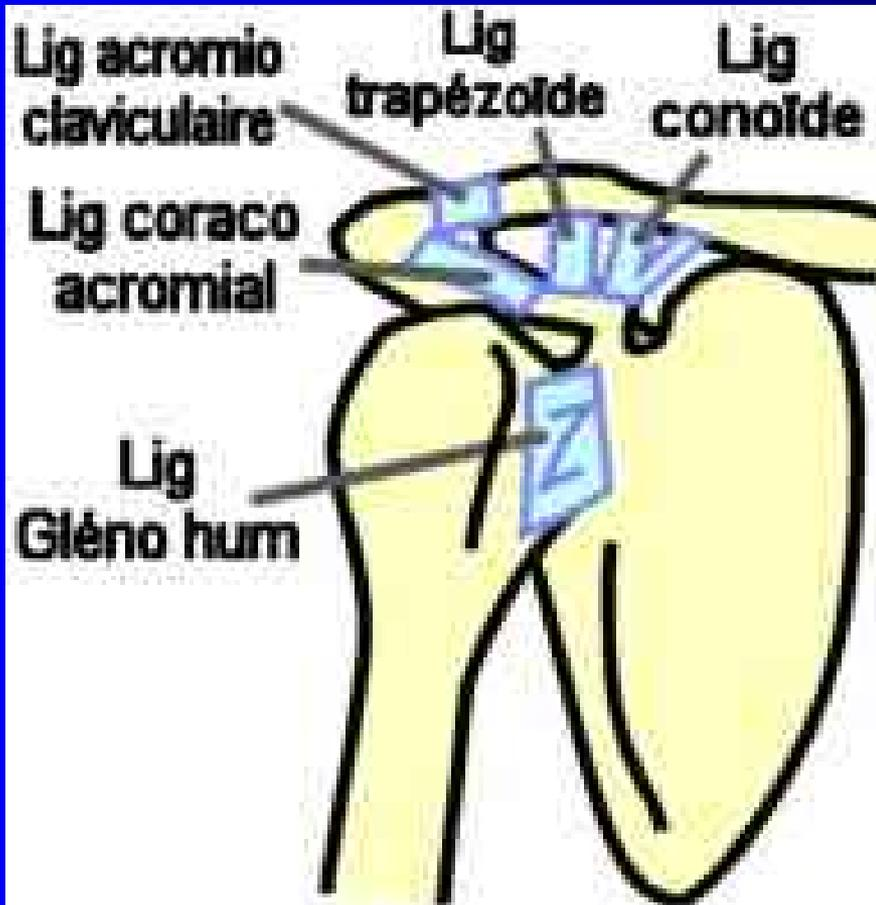

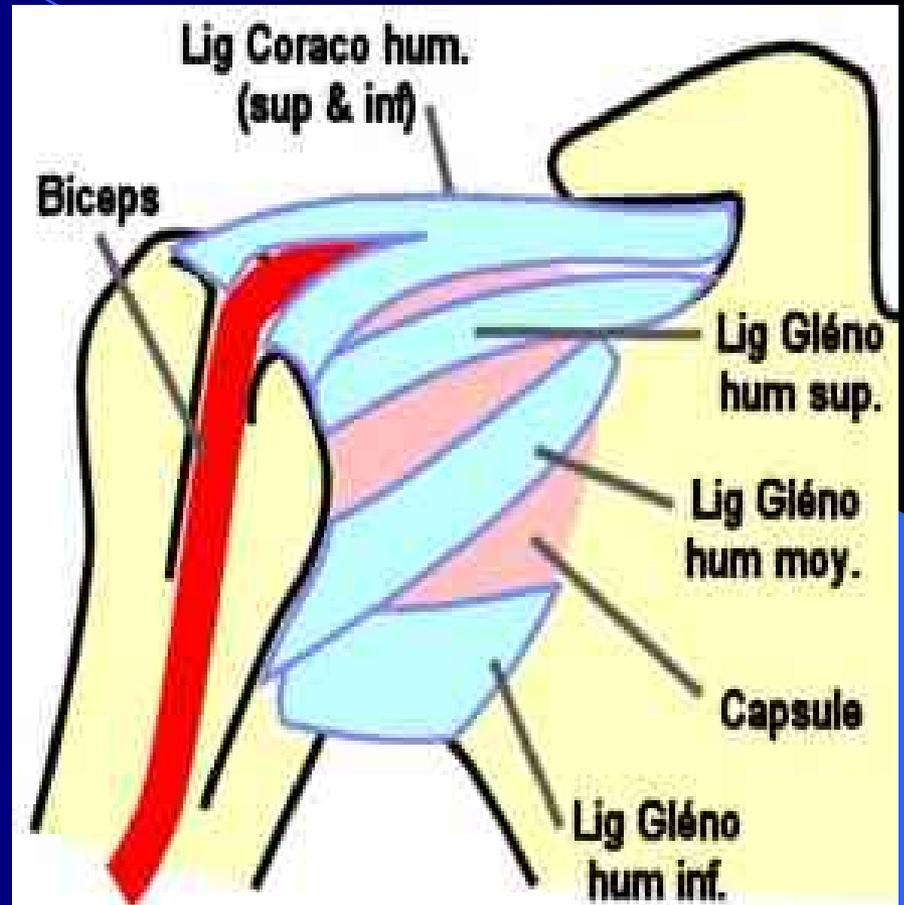

★ VUE POSTÉRIEURE ★



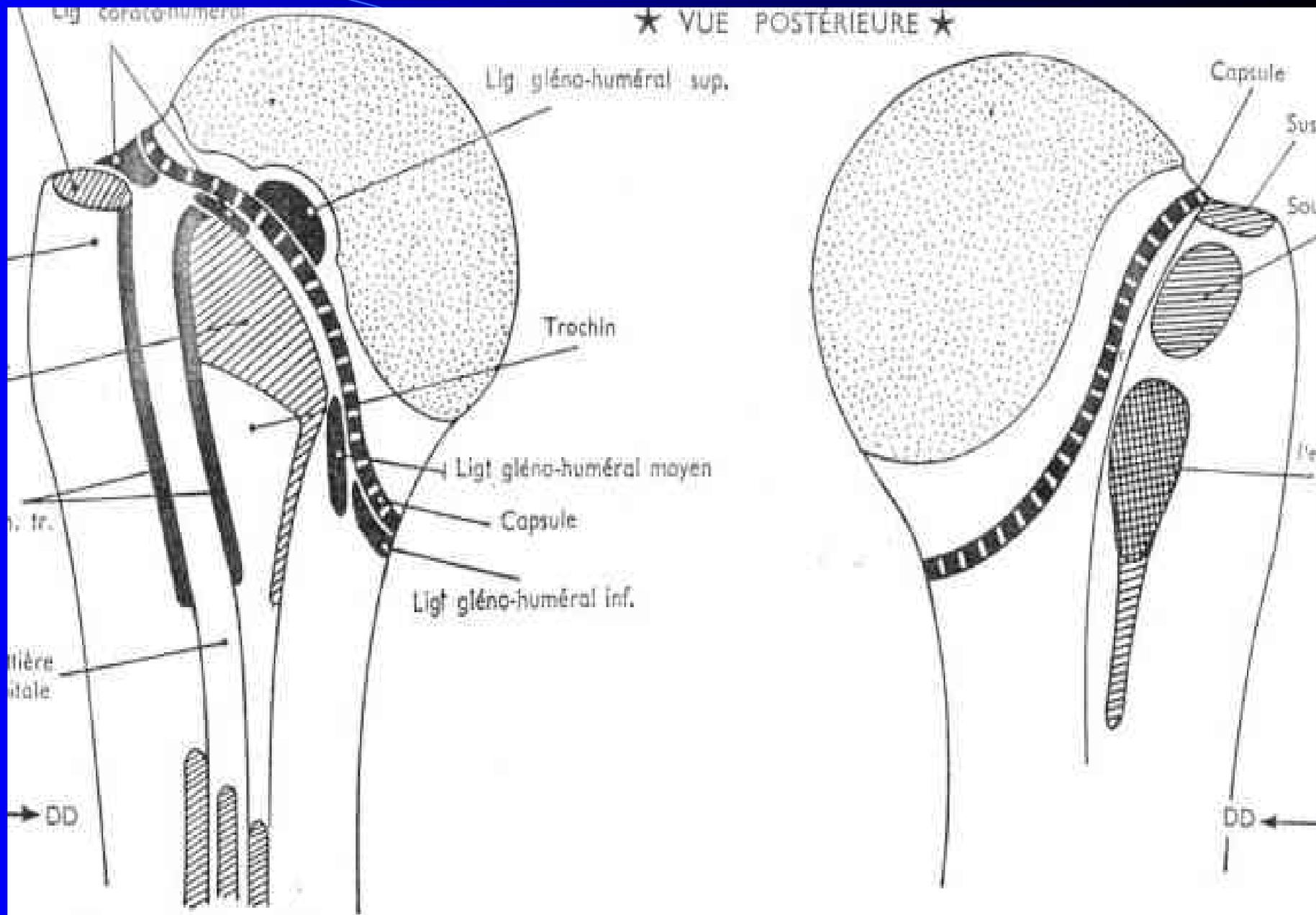

★ VUE EXTERNE ★

★ VUE INTERNE ★

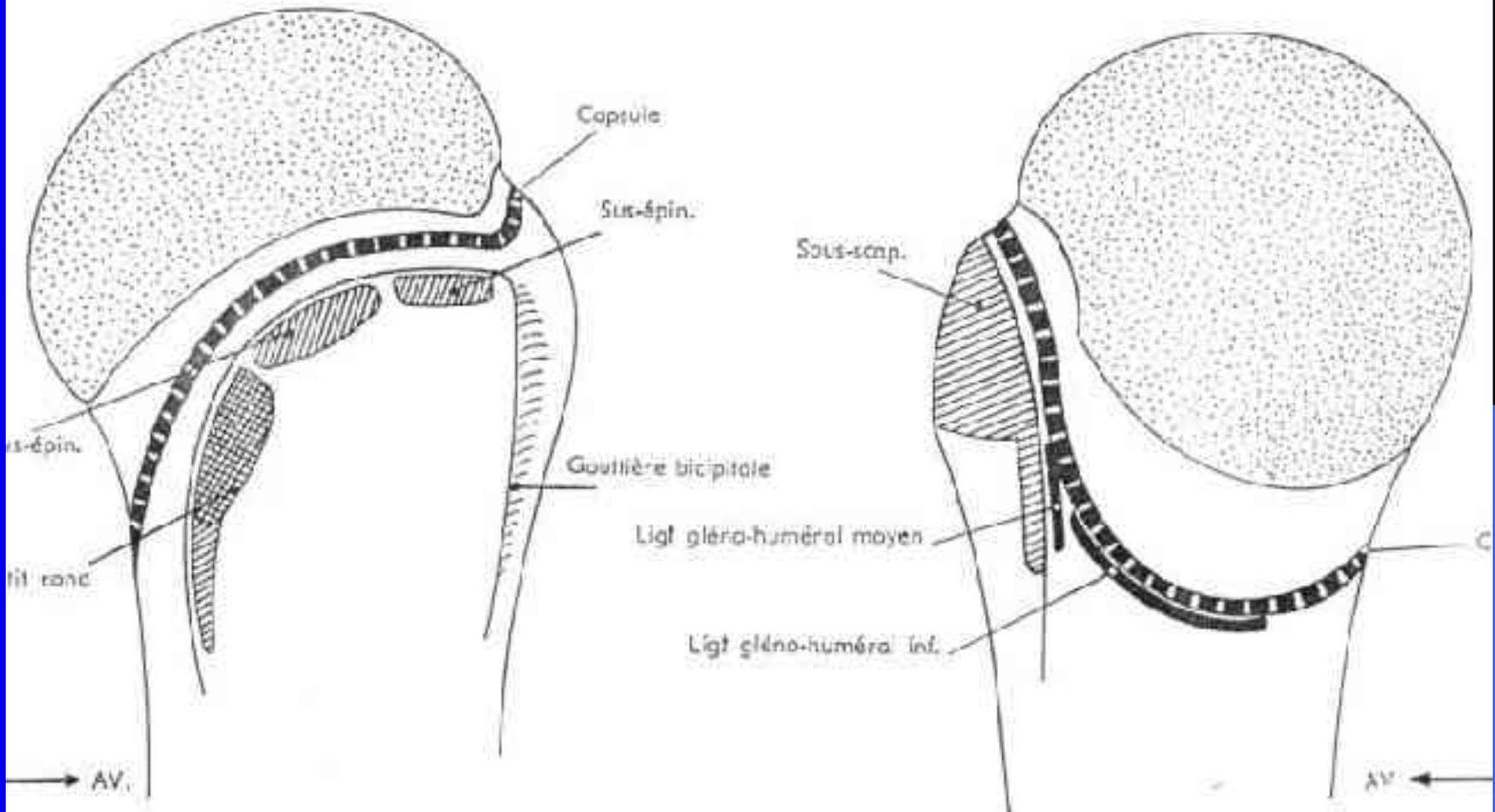

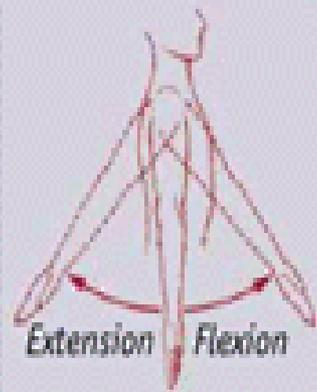

Extension Flexion



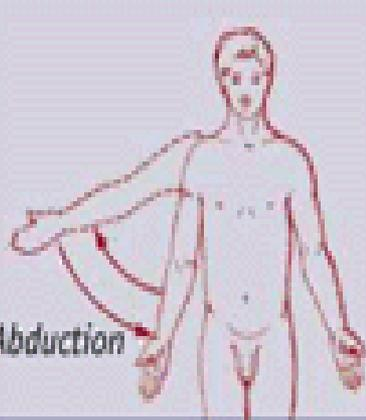

Abduction



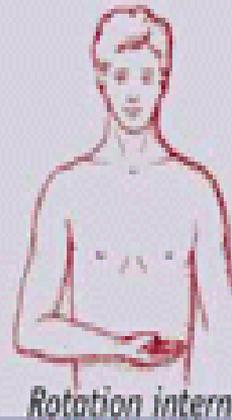

Rotation interne



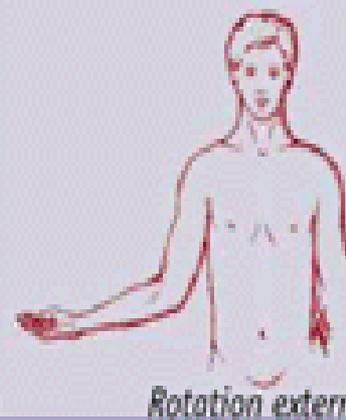

Rotation externe



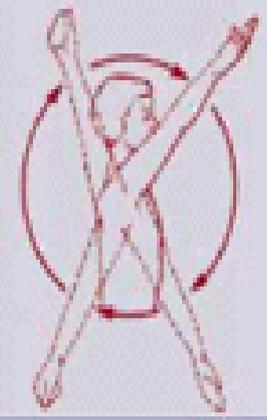

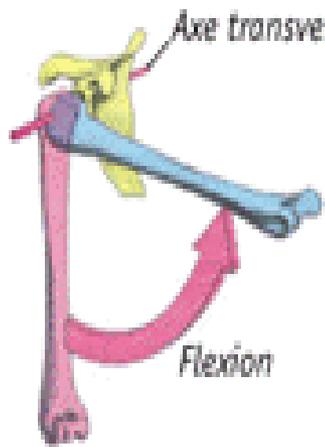

Flexion



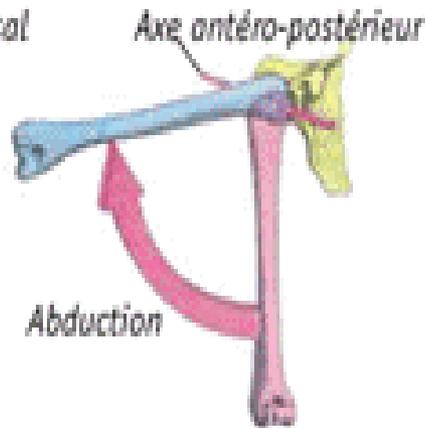

Abduction



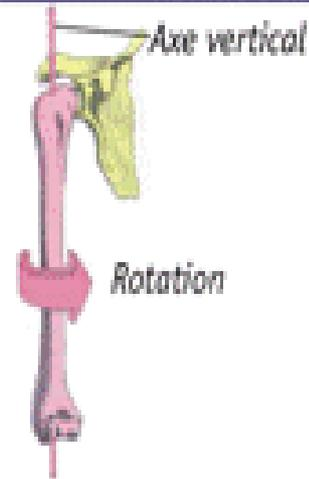

Rotation

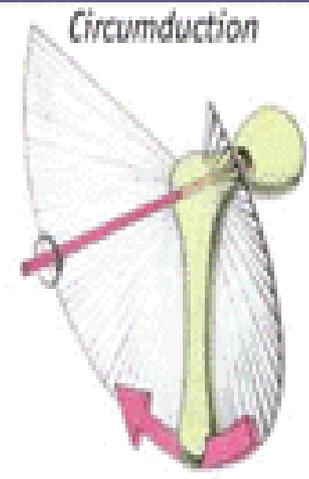

Circumduction

LE COUDE

(anatomie)
(arthrologie)
(cinésiologie)





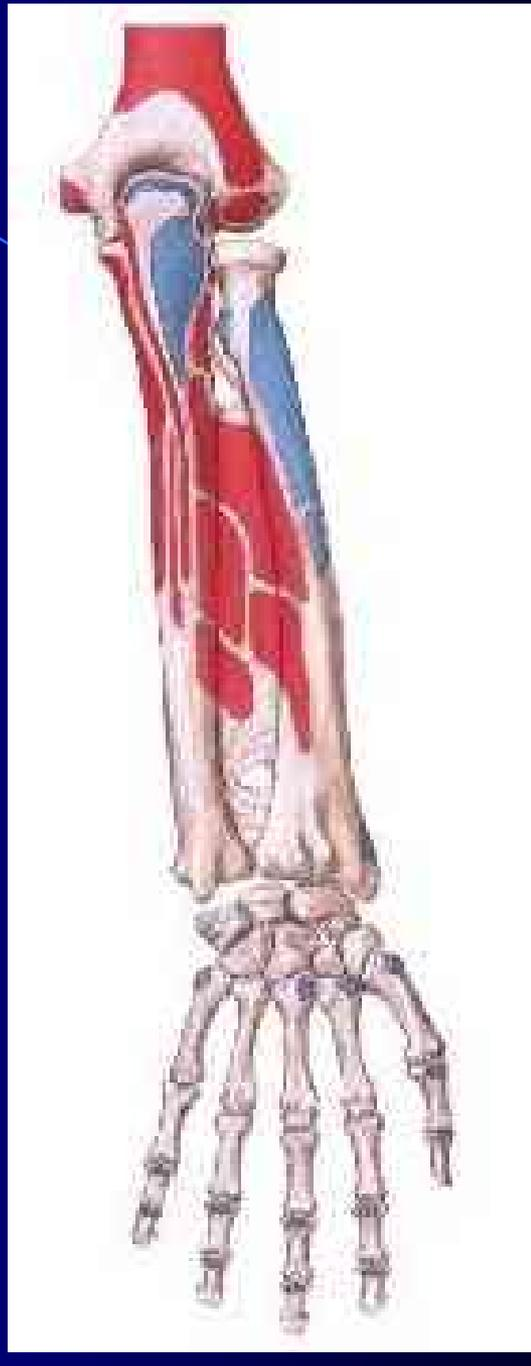

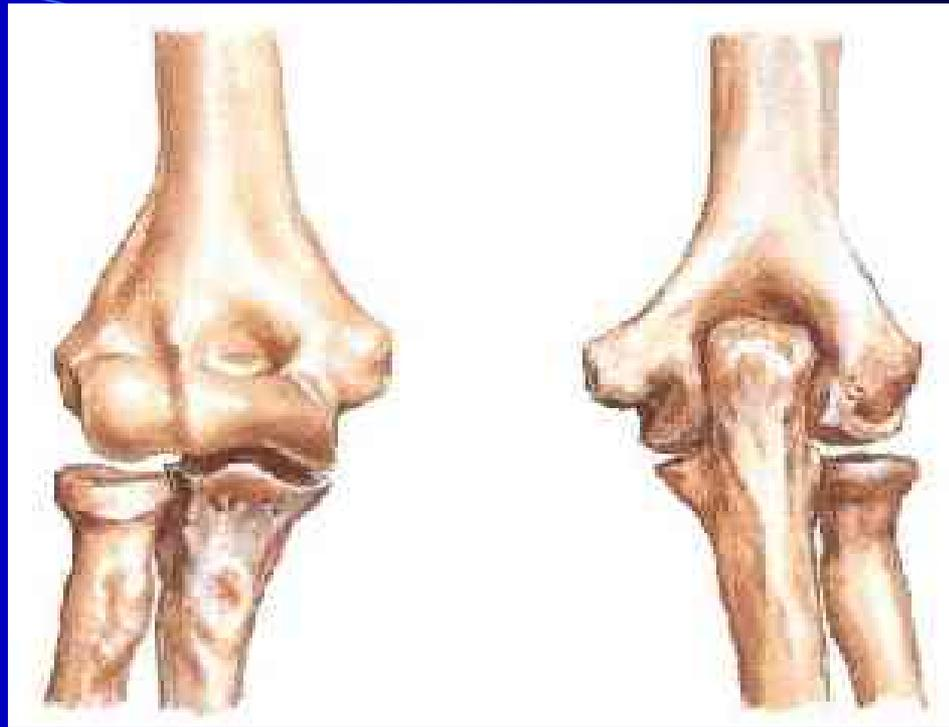

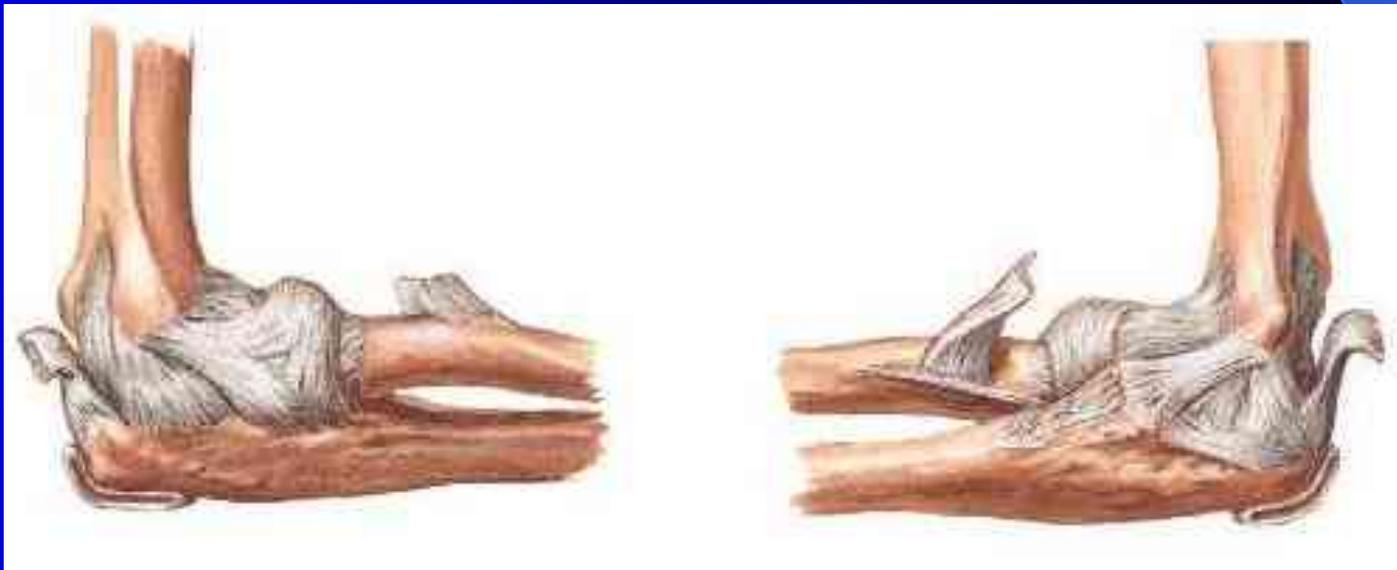

Lig latéral interne

F. ant

F. post

F. moy

Lig latéral externe

F. ant

F. post

F. moy

Lig annulaire







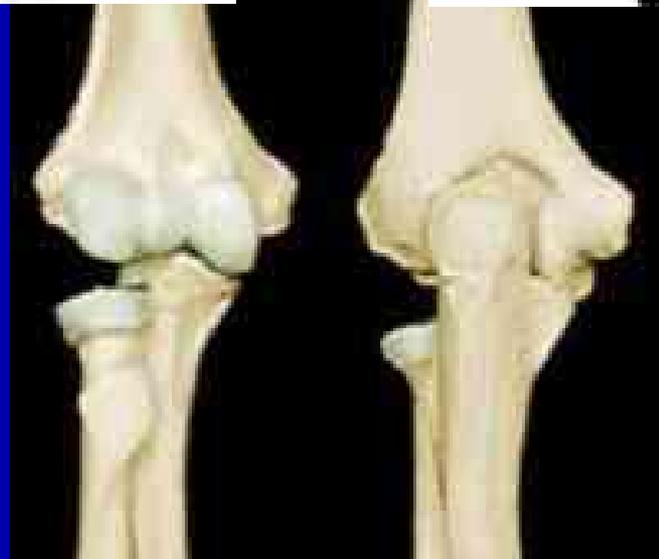

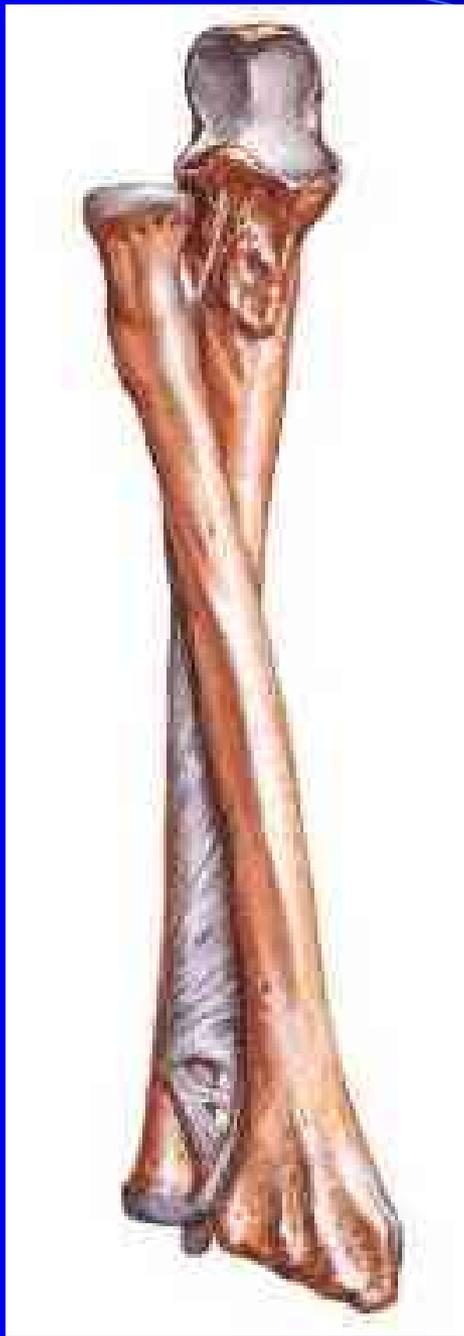

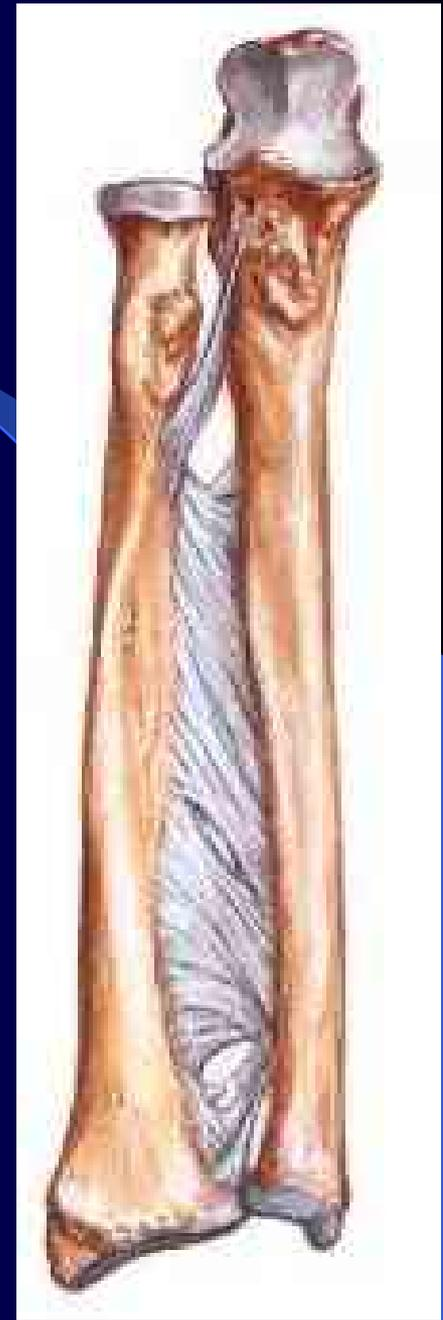

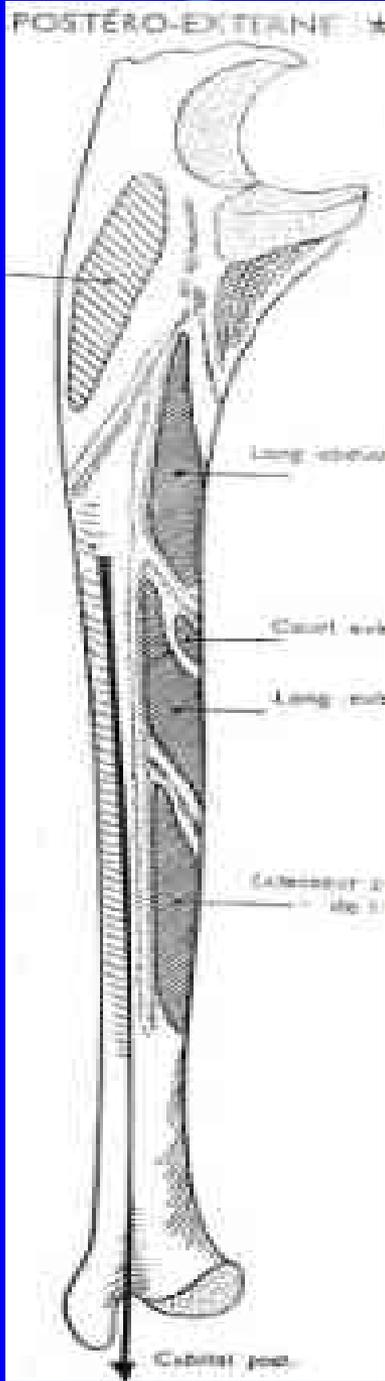

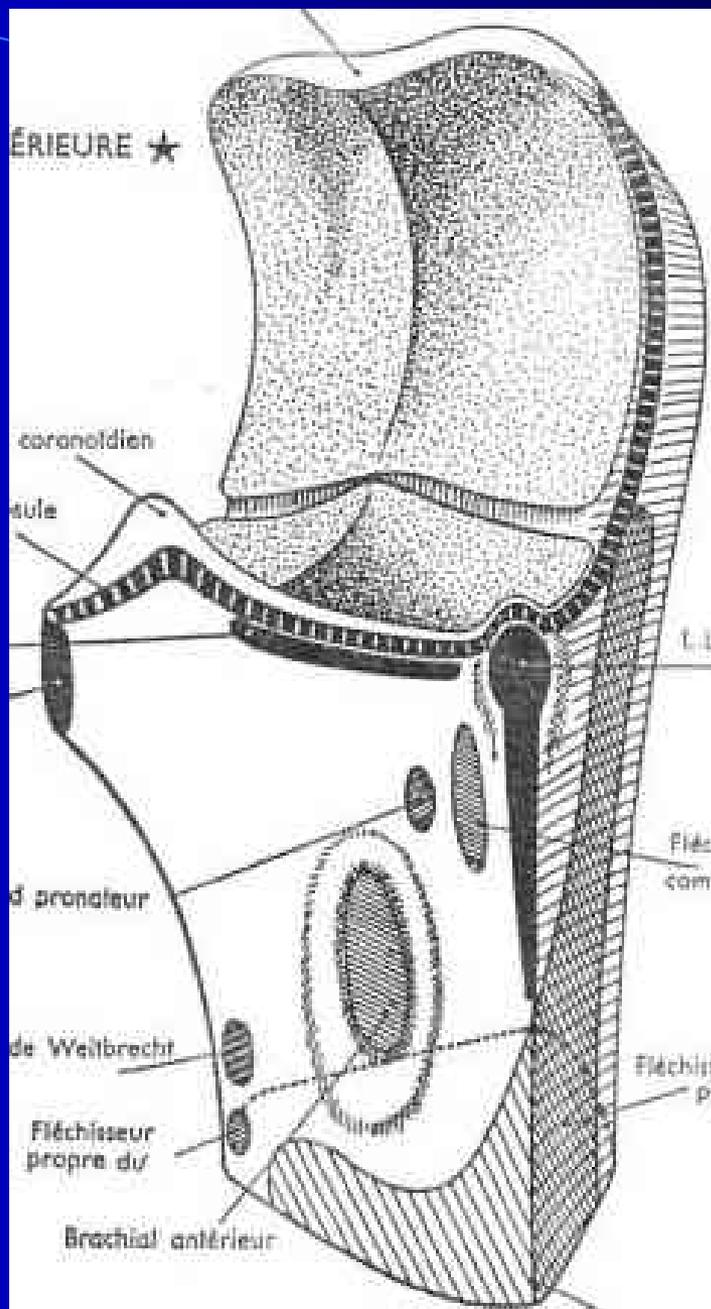

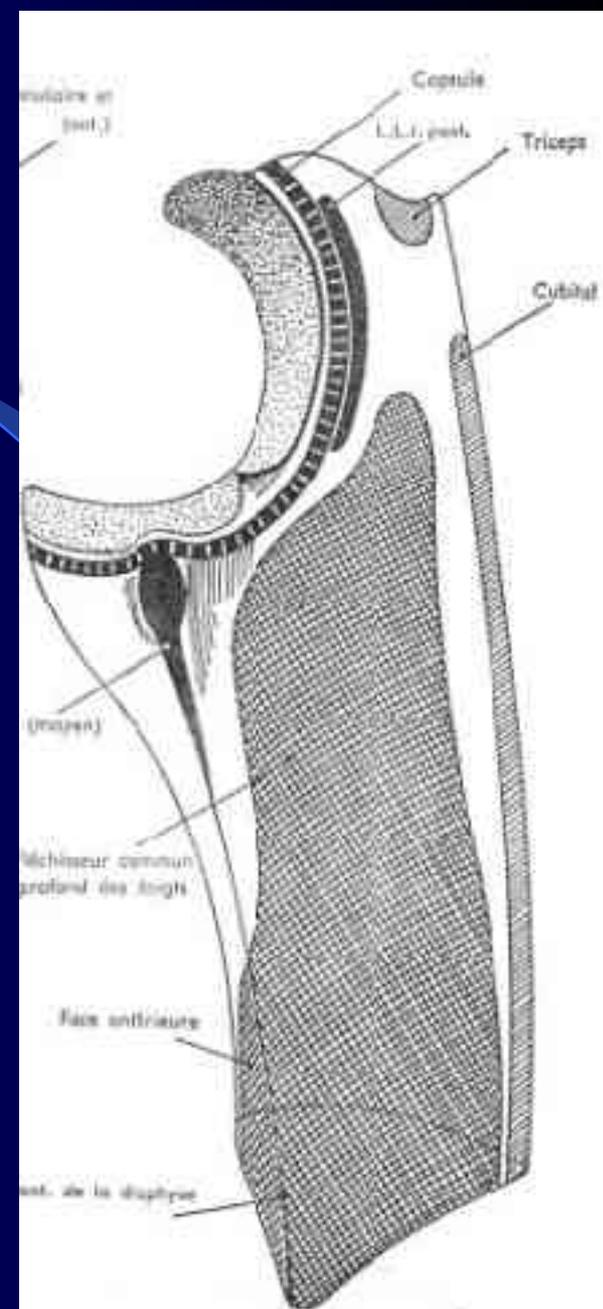

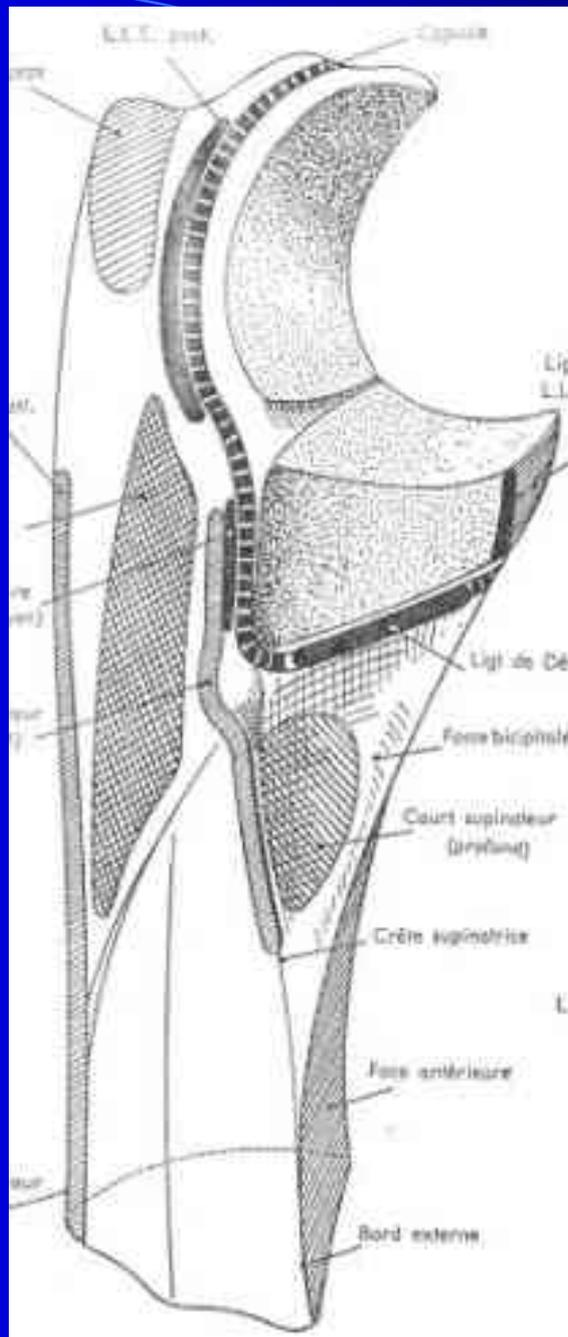

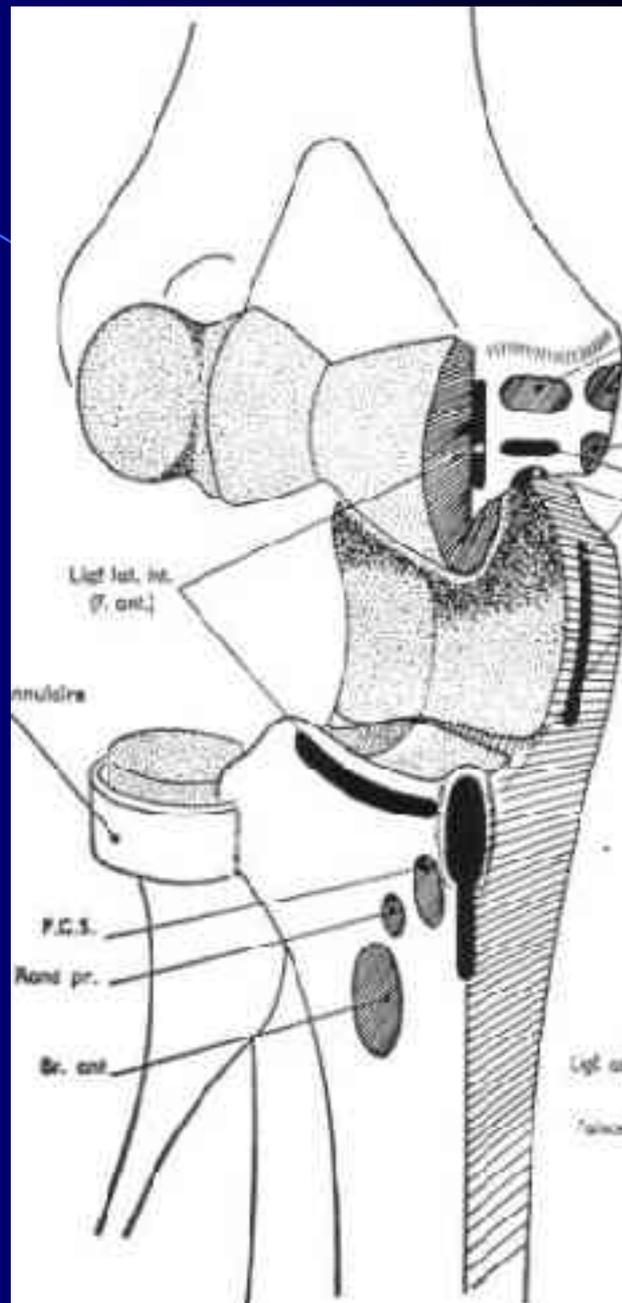

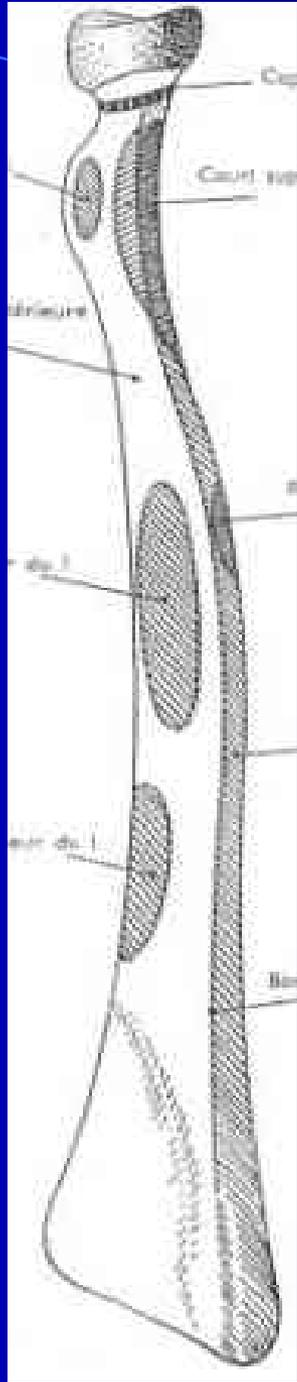

LE POIGNET

(anatomie)
(arthrologie)
(cinésiologie)

Radio de la main



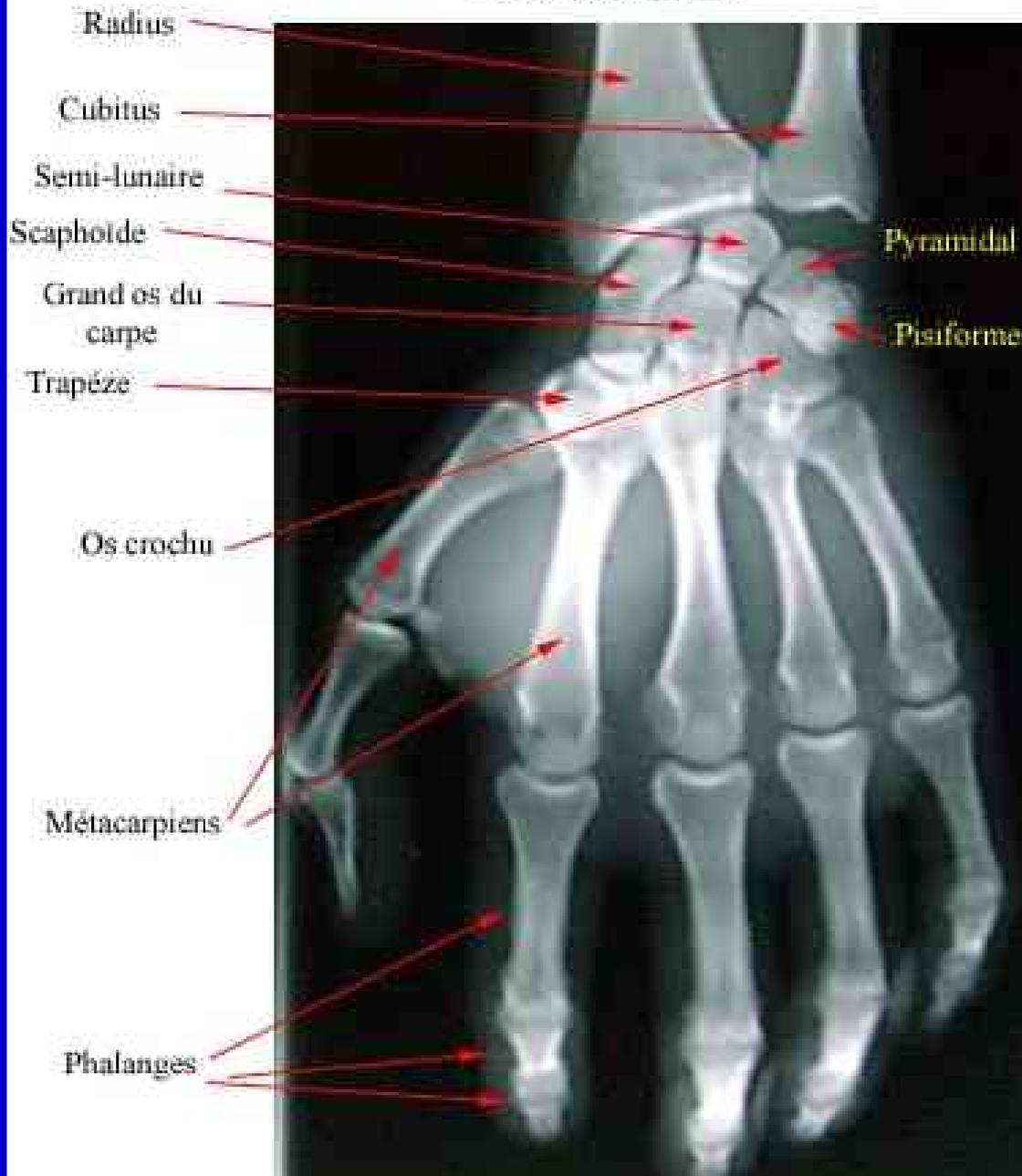

La main



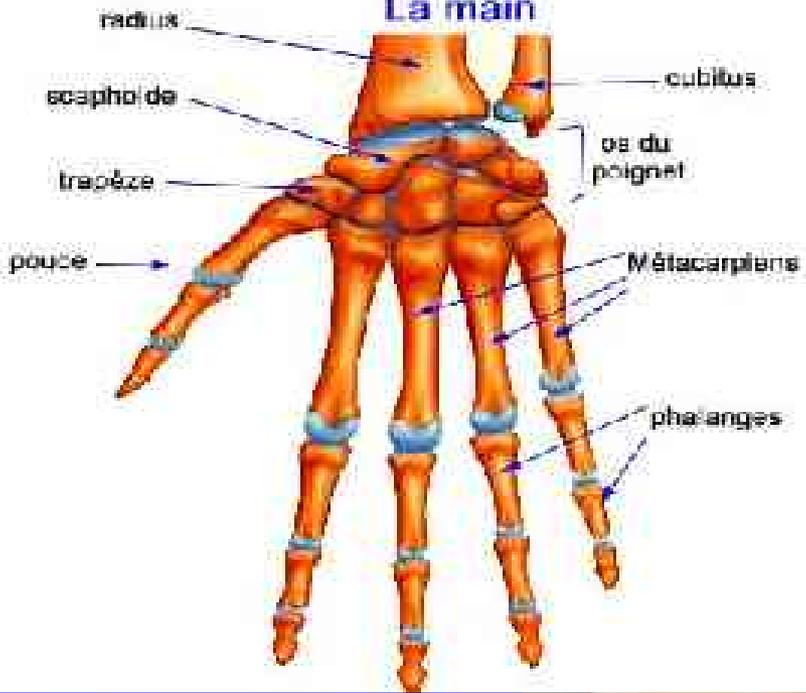

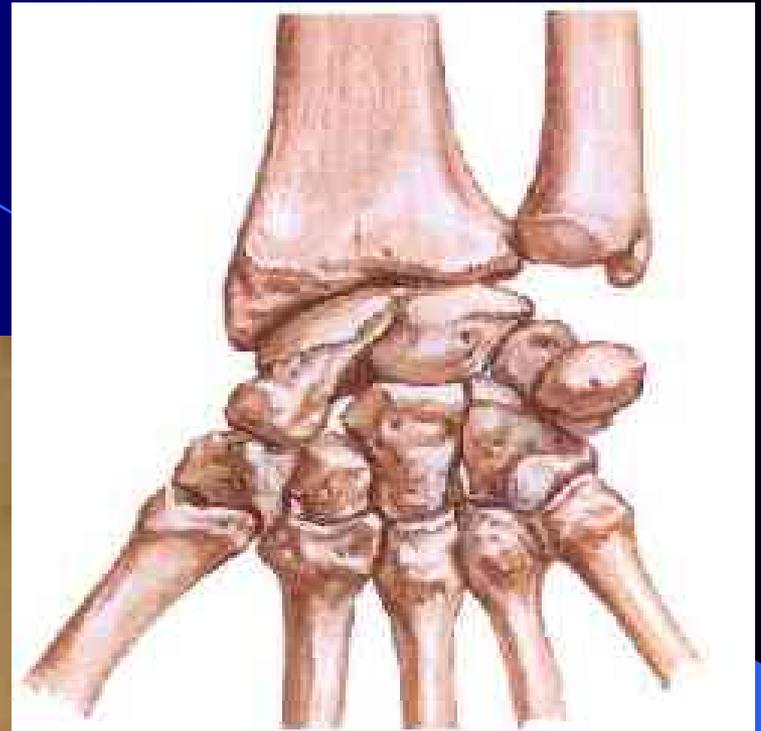

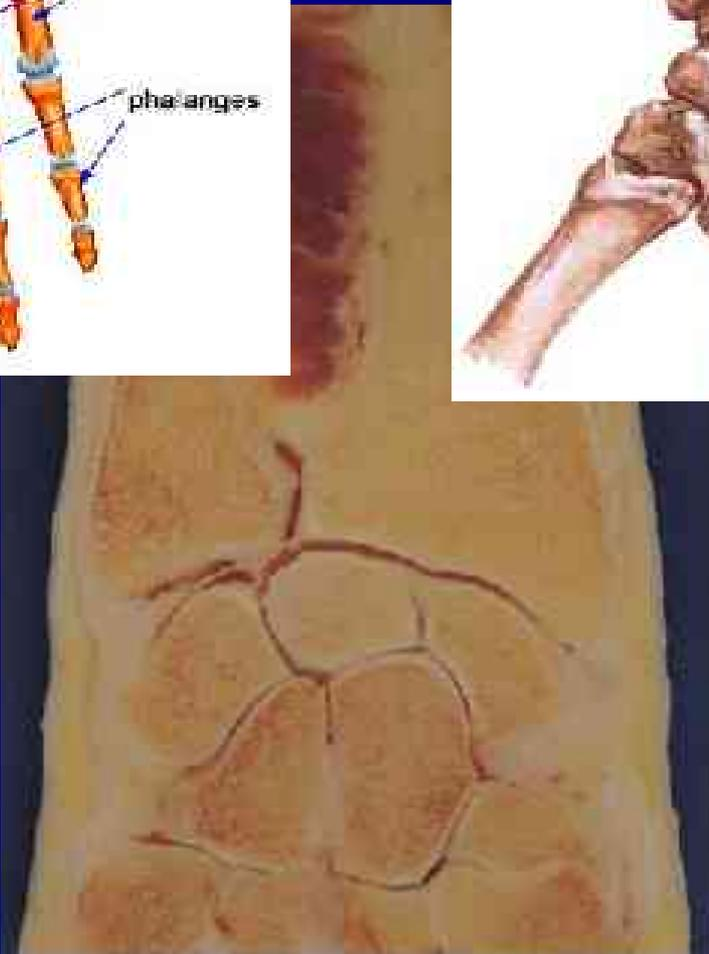

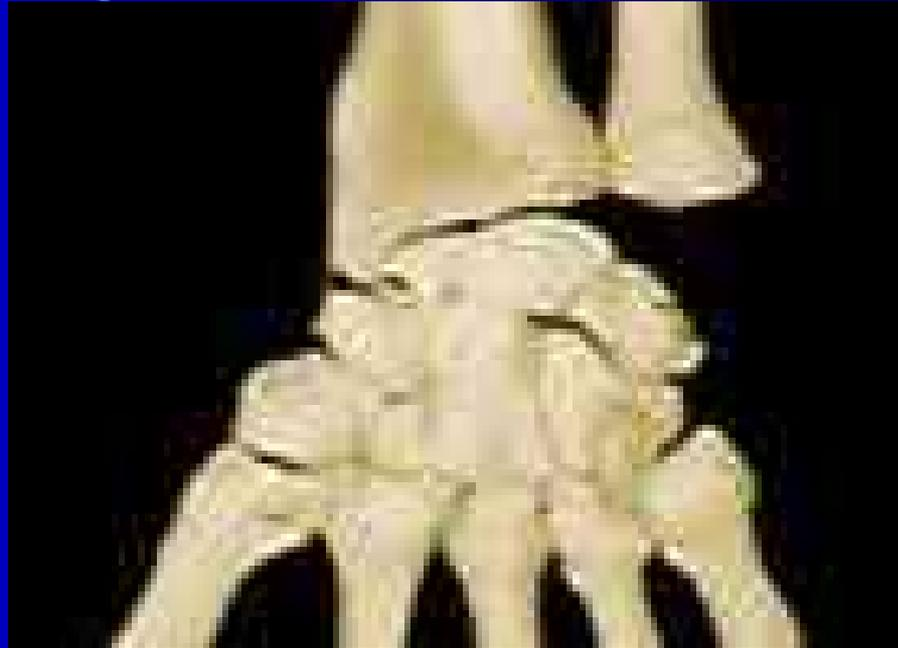

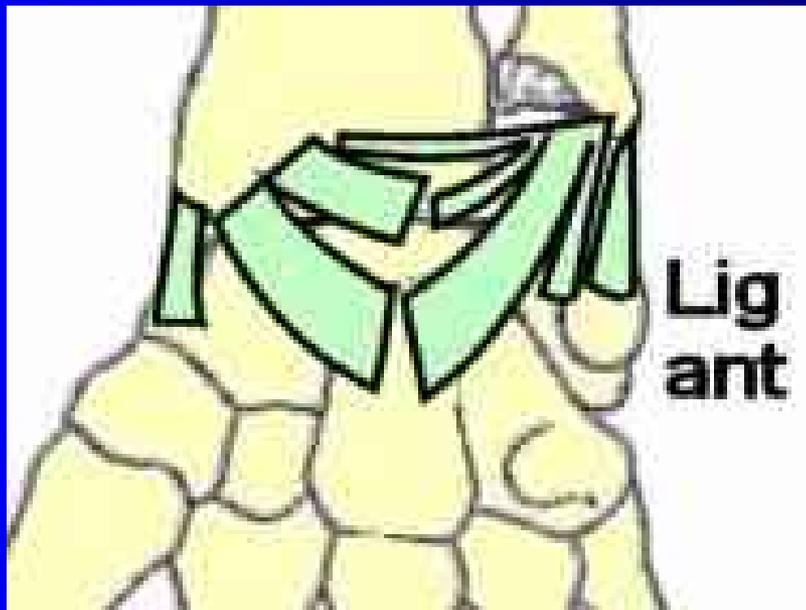

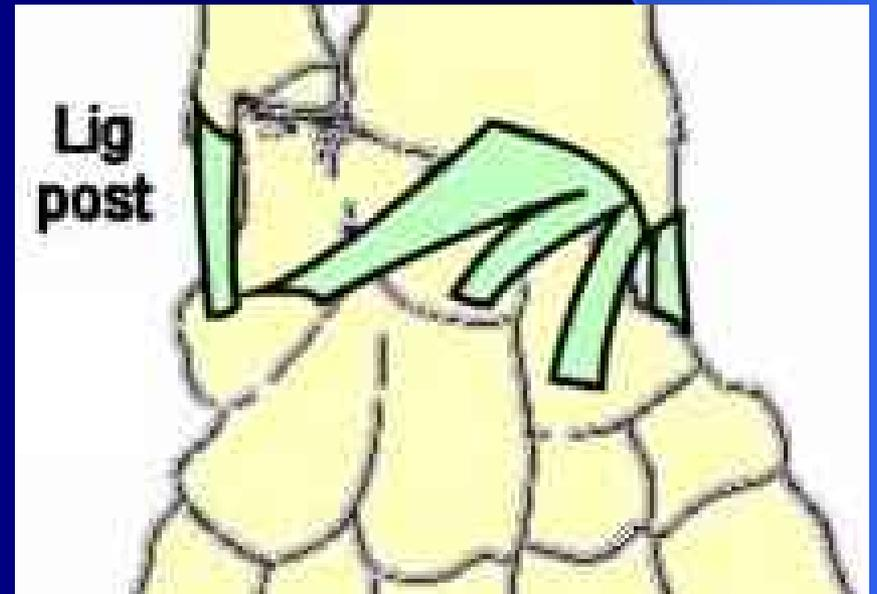

Membre inférieur

(myologie)

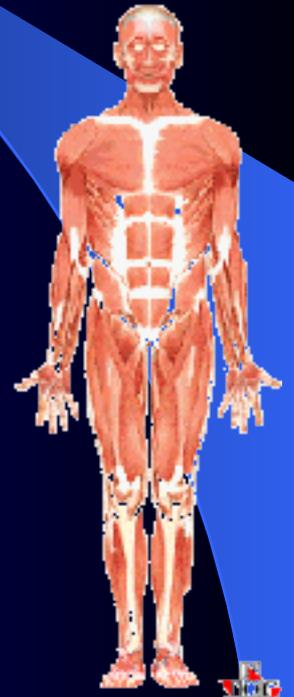

Membre supérieur : vue de profil



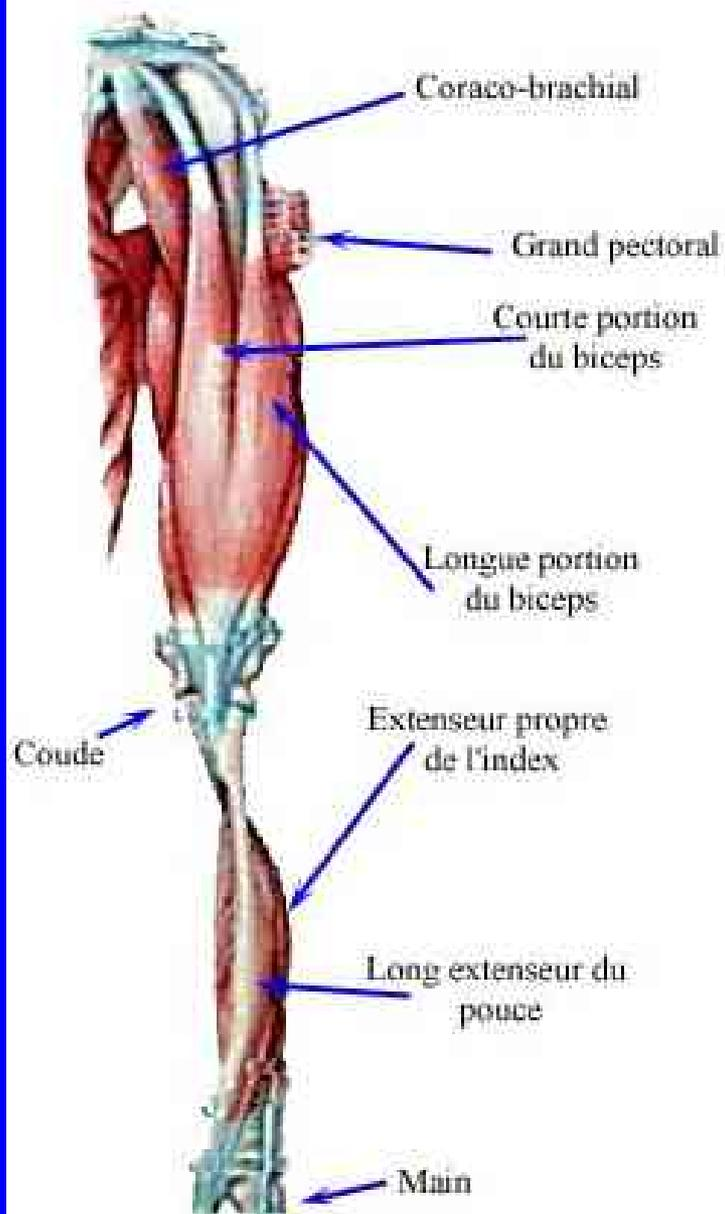

Membre supérieur : vue de face

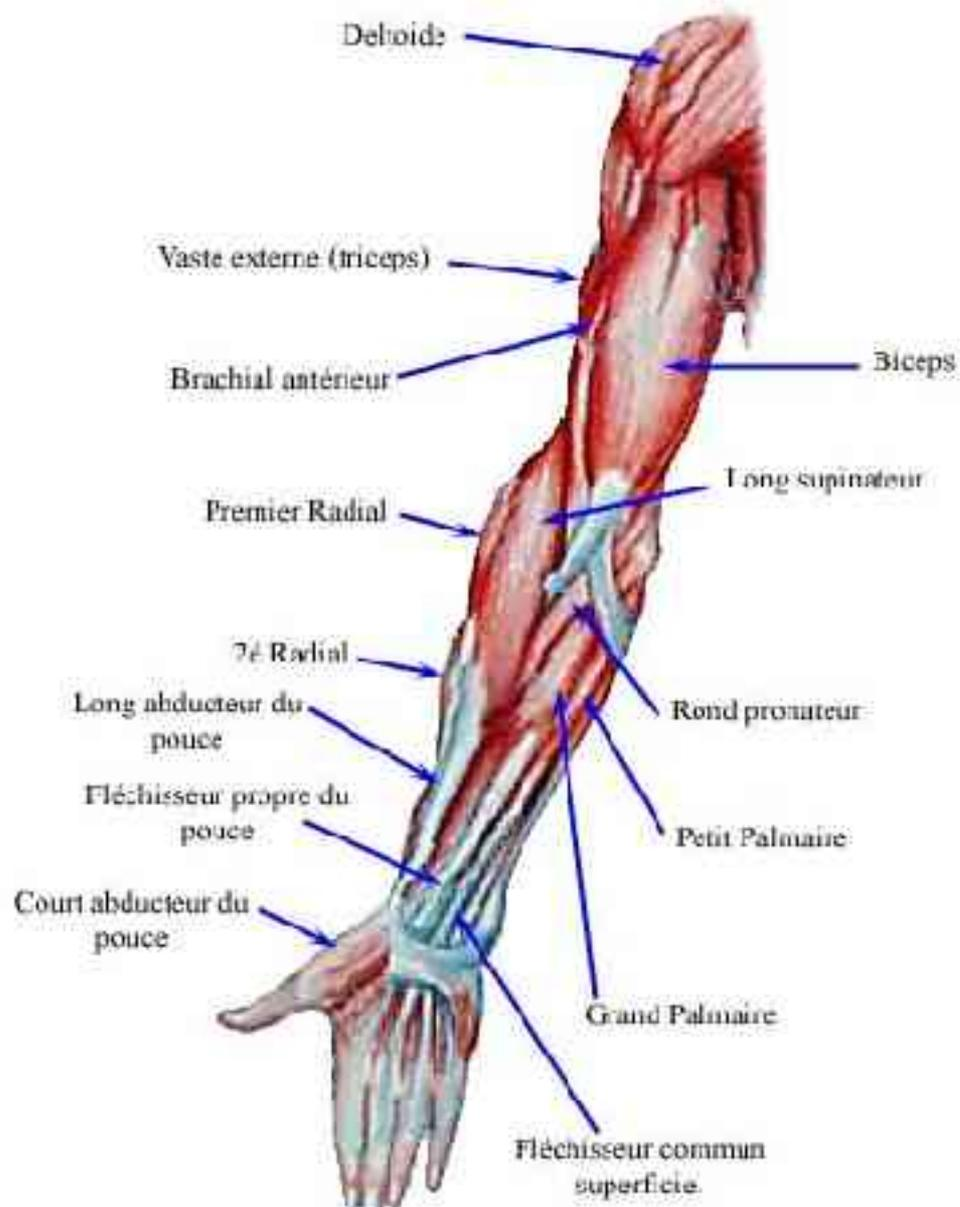

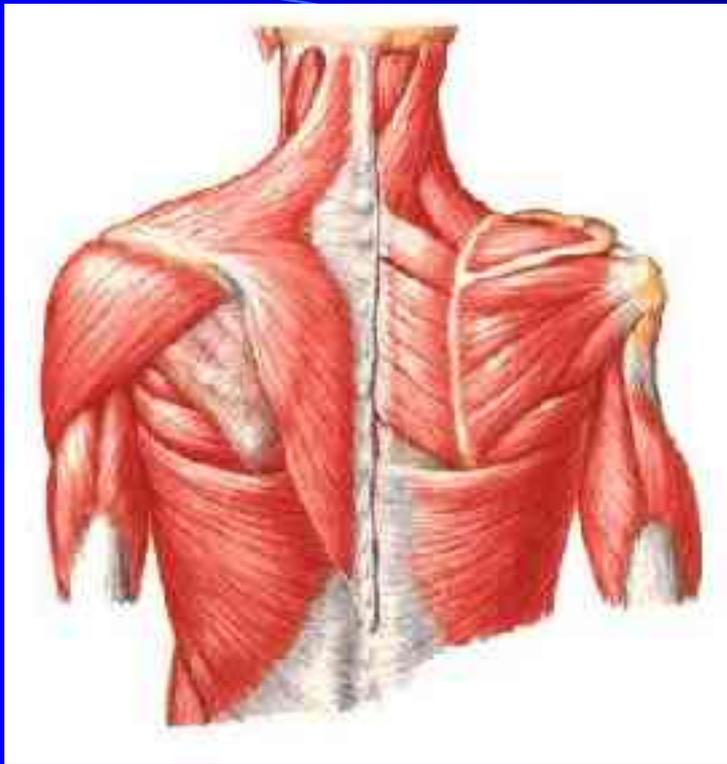

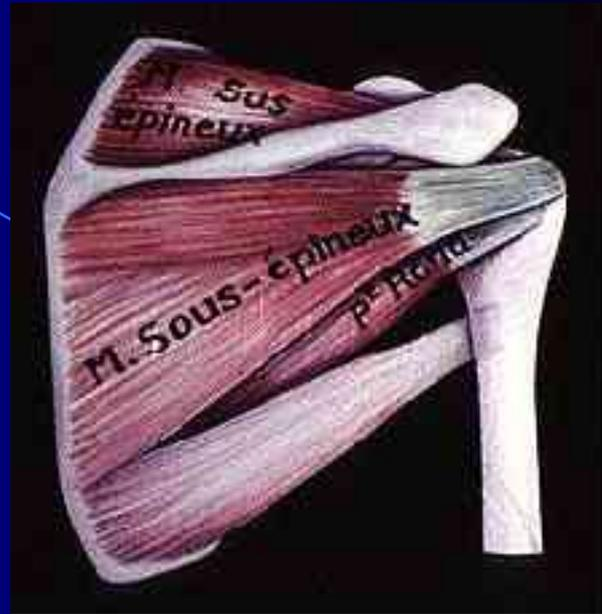

• Anatomie de la coiffe







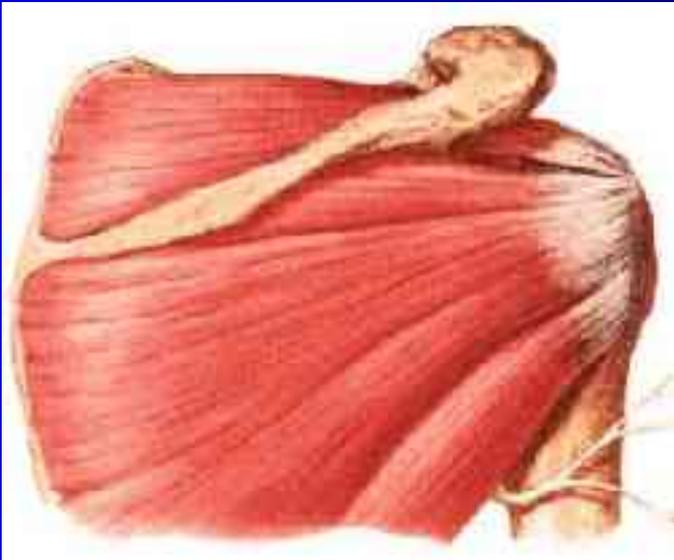

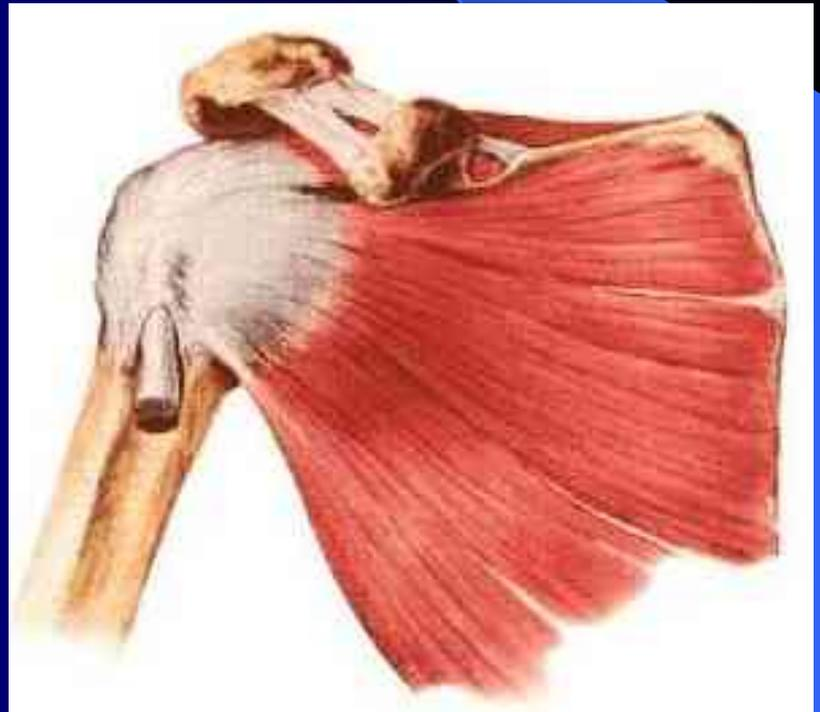

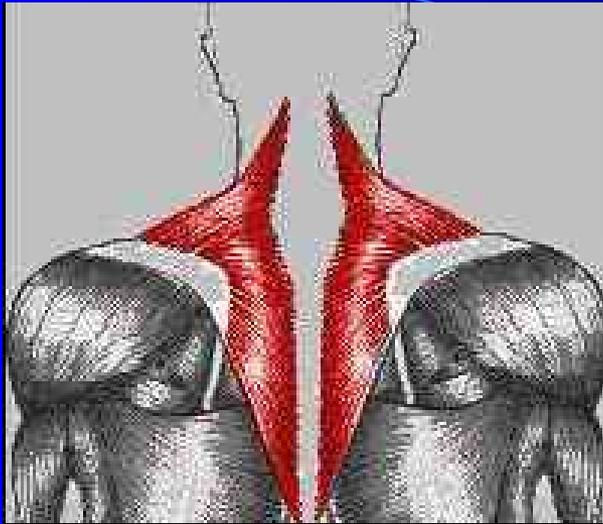

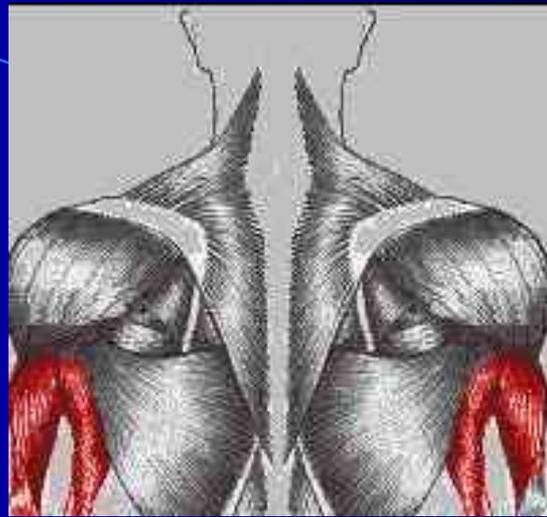

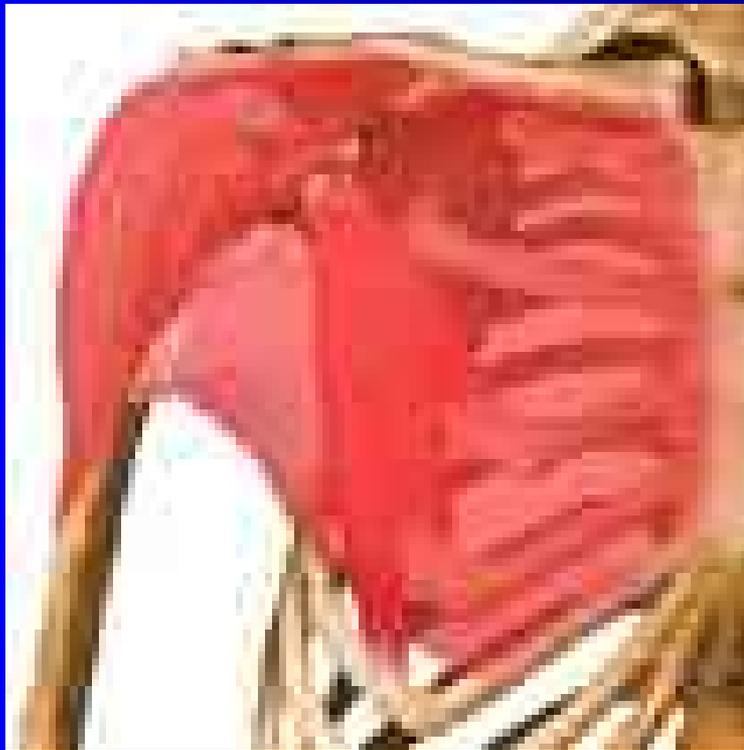

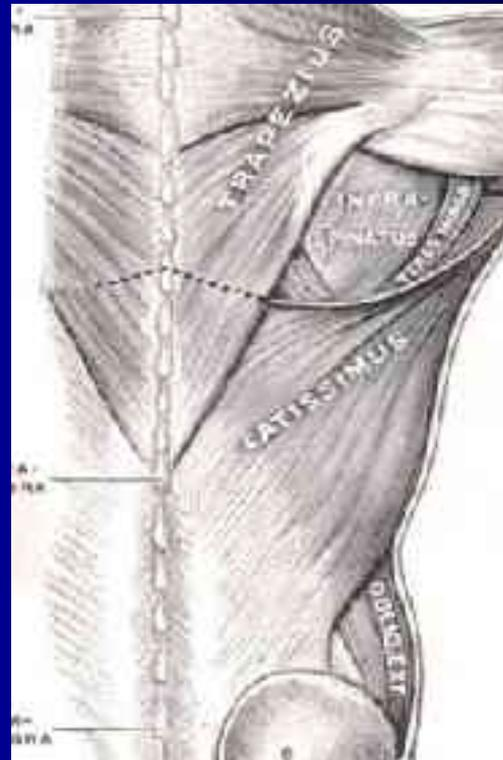

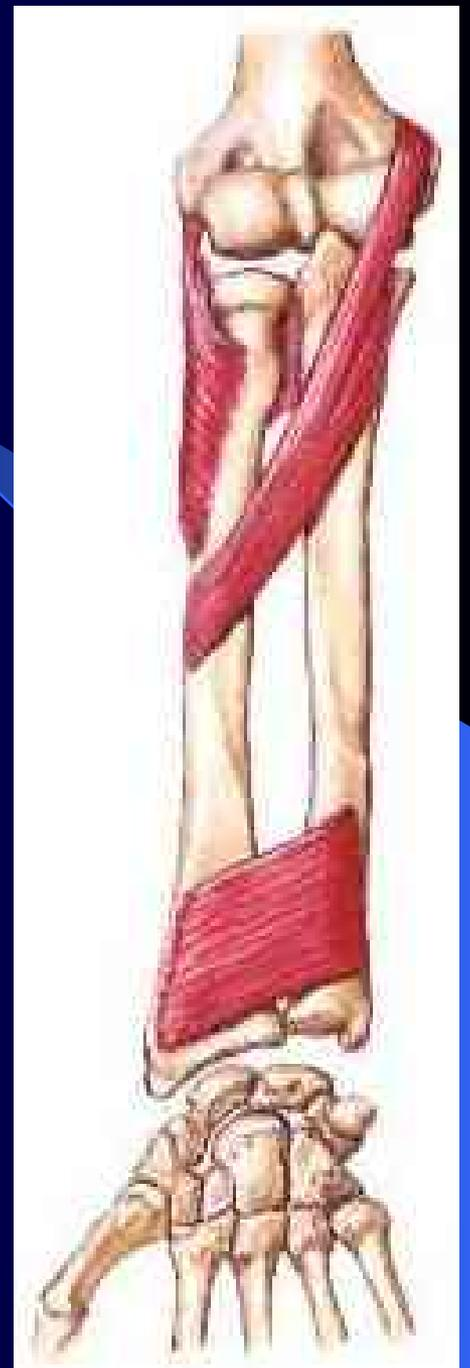

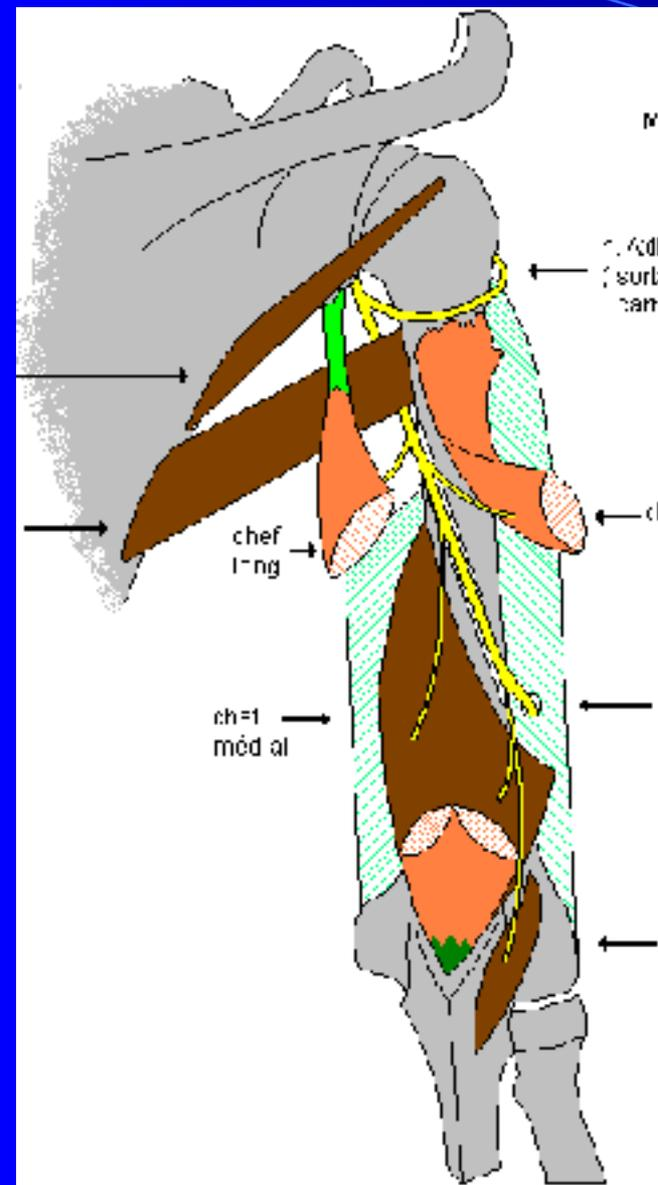

Le muscle Triceps brachial

